

Teaching NeuroImage: Intraventricular Fetus-in-Fetu With Extensive De Novo Gain in Genetic Copy Number

Zongze Li, MD, Li Ma, MD, PhD, Yuanli Zhao, MD, PhD, and Chunde Li, MD

Neurology® 2023;100:444-445. doi:10.1212/WNL.0000000000201578

Correspondence

Dr. Li
lichunde@bjtth.org

Figure 1 Imaging of Fetus-in-Fetu



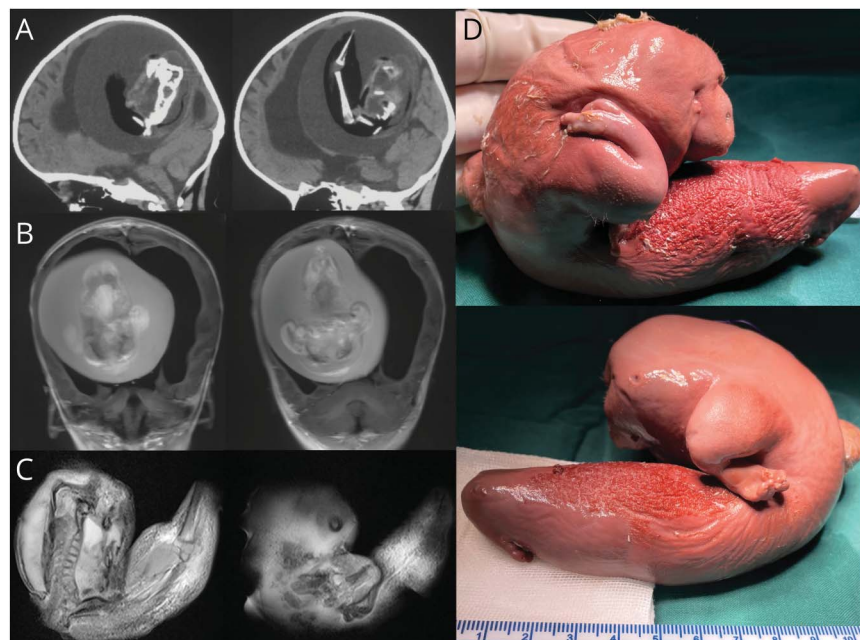

Head CT (A) and T1-weighted image (B) of an infant showing hydrocephalus, compressed brain, and intraventricular mass with vertebral column, femur, and tibia. T1-weighted image of the mass revealing spinal bifida (C). The fetiform mass with upper limb and finger-like buds (D).

An intraventricular fetus-in-fetu, a malformed monozygotic diamniotic twin, was identified in a 1-year-old girl with motor delay and enlarged head circumference (Figure 1). After surgical removal, whole-genome sequencing revealed identical single-nucleotide variants in the host child and fetus-in-fetu, with extensive de novo copy number gains in the fetus-in-fetu (Figure 2, eMethods, links.lww.com/WNL/C529), suggesting the significance of copy number variation during embryogenesis.

The intracranial fetus-in-fetu is proposed to arise from unseparated blastocysts. The conjoined parts develop into the forebrain of host fetus and envelop the other embryo during neural plate folding.¹ Fetus-in-fetu can be distinguished from teratomas based on the younger age of presenting patients and the presence of vertebrae or internal organs.²

MORE ONLINE

Teaching Slides

links.lww.com/WNL/C530

From the Department of Neurosurgery (Z.L.), Huashan Hospital, Fudan University, Shanghai, P.R.China; Department of Neurosurgery (L.M., Y.Z., C.L.), Beijing Tiantan Hospital, Capital Medical University, P.R.China; and Department of Neurosurgery (Y.Z.), Peking University International Hospital, Beijing, P.R.China.

Go to Neurology.org/N for full disclosures. Funding information and disclosures deemed relevant by the authors, if any, are provided at the end of the article.

Figure 2 Copy Number Duplication in Fetus-in-Fetu



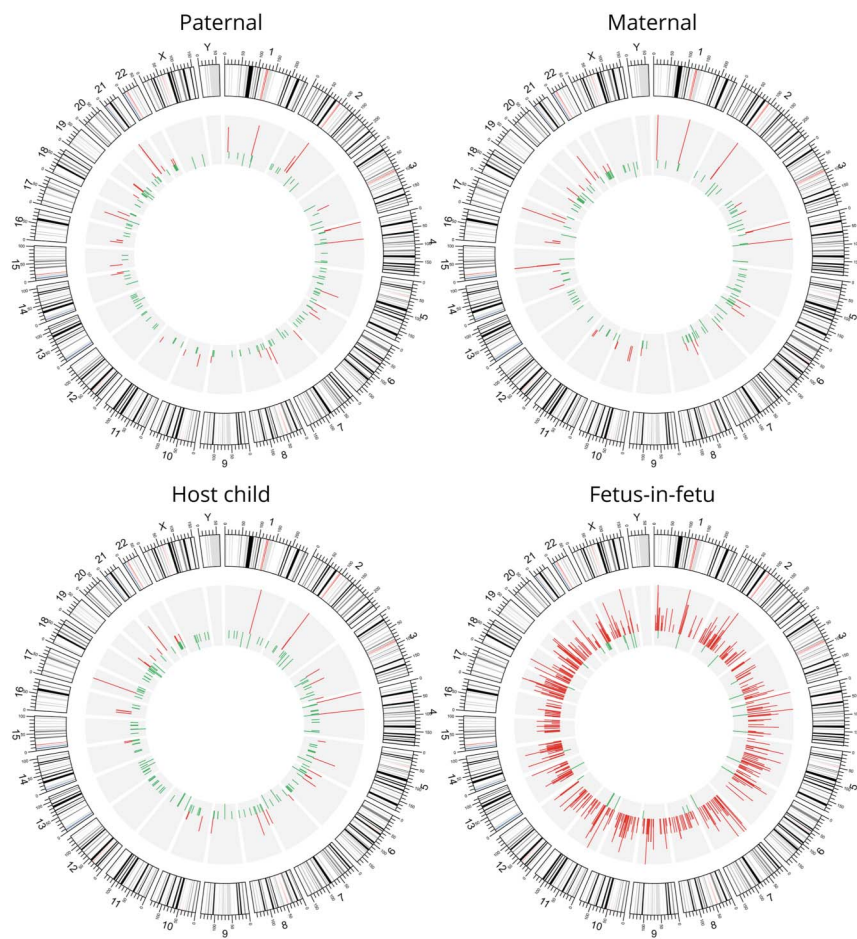

Red bands indicating copy number gain.

Author Contributions

Z. Li: drafting/revision of the manuscript for content, including medical writing for content. L. Ma: study concept or design; analysis or interpretation of data. Y. Zhao: major role in the acquisition of data; study concept or design. C. Li: major role in the acquisition of data; Study concept or design.

Study Funding

This project was supported by the National Natural Science Foundation of China (81801140 to Dr Ma and 81571110, 81771234 to Dr Zhao).

Disclosure

The authors report no relevant disclosures. Go to [Neurology.org/N](https://www.neurology.org/N) for full disclosures.

Publication History

Received by *Neurology* June 17, 2022. Accepted in final form October 6, 2022. Submitted and externally peer reviewed. The handling editor was Resident and Fellow Section Editor Whitley Aamodt, MD, MPH.

References

1. Miura S, Miura K, Yamamoto T, et al. Origin and mechanisms of formation of fetus-in-fetu: two cases with genotype and methylation analyses. *Am J Med Genet A*. 2006;140A(16), 1737-1743.
2. Huddle LN, Fuller C, Powell T, et al. Intraventricular twin fetuses in fetu. *J Neurosurg Pediatr*. 2012;9(1), 17-23.

Neurology[®]

Teaching NeuroImage: Intraventricular Fetus-in-Fetu With Extensive De Novo Gain in Genetic Copy Number

Zongze Li, Li Ma, Yuanli Zhao, et al.

Neurology 2023;100;444-445 Published Online before print December 12, 2022

DOI 10.1212/WNL.0000000000201578

This information is current as of December 12, 2022

Updated Information & Services	including high resolution figures, can be found at: http://n.neurology.org/content/100/9/444.full
References	This article cites 2 articles, 0 of which you can access for free at: http://n.neurology.org/content/100/9/444.full#ref-list-1
Subspecialty Collections	This article, along with others on similar topics, appears in the following collection(s): All Genetics http://n.neurology.org/cgi/collection/all_genetics All Pediatric http://n.neurology.org/cgi/collection/all_pediatric
Permissions & Licensing	Information about reproducing this article in parts (figures, tables) or in its entirety can be found online at: http://www.neurology.org/about/about_the_journal#permissions
Reprints	Information about ordering reprints can be found online: http://n.neurology.org/subscribers/advertise

Neurology® is the official journal of the American Academy of Neurology. Published continuously since 1951, it is now a weekly with 48 issues per year. Copyright © 2022 American Academy of Neurology. All rights reserved. Print ISSN: 0028-3878. Online ISSN: 1526-632X.

