

Differentiating Multiple Sclerosis From AQP4-Neuromyelitis Optica Spectrum Disorder and MOG-Antibody Disease With Imaging

Rosa Cortese, MD, PhD, Ferran Prados Carrasco, PhD, Carmen Tur, MD, PhD, Alessia Bianchi, MD, Wallace Brownlee, MD, PhD, Floriana De Angelis, MD, PhD, Isabel De La Paz, MSc, Francesco Grussu, PhD, Lukas Haider, MD, PhD, Anu Jacob, MD, PhD, Baris Kanber, PhD, Lise Magnollay, PhD, Richard S. Nicholas, MD, PhD, Anand Trip, MD, PhD, Marios Yiannakas, PhD, Ahmed T. Toosy, MD, PhD, Yael Hacohen, MD, PhD, Frederik Barkhof, MD, PhD, and Olga Ciccarelli, MD, PhD, FRCP

Correspondence

Dr. Ciccarelli
o.ciccarelli@ucl.ac.uk

Neurology® 2023;100:e308-e323. doi:10.1212/WNL.000000000201465

Abstract

Background and Objectives

Relapsing-remitting multiple sclerosis (RRMS), aquaporin-4 antibody–positive neuromyelitis optica spectrum disorder (AQP4-NMOSD), and myelin oligodendrocyte glycoprotein antibody–associated disease (MOGAD) may have overlapping clinical features. There is an unmet need for imaging markers that differentiate between them when serologic testing is unavailable or ambiguous. We assessed whether imaging characteristics typical of MS discriminate RRMS from AQP4-NMOSD and MOGAD, alone and in combination.

Methods

Adult, nonacute patients with RRMS, AQP4-NMOSD, and MOGAD and healthy controls were prospectively recruited at the National Hospital for Neurology and Neurosurgery (London, United Kingdom) and the Walton Centre (Liverpool, United Kingdom) between 2014 and 2019. They underwent conventional and advanced brain, cord, and optic nerve MRI and optical coherence tomography (OCT).

Results

A total of 91 consecutive patients (31 RRMS, 30 AQP4-NMOSD, and 30 MOGAD) and 34 healthy controls were recruited. The most accurate measures differentiating RRMS from AQP4-NMOSD were the proportion of lesions with the central vein sign (CVS) (84% vs 33%, accuracy/specificity/sensitivity: 91/88/93%, $p < 0.001$), followed by cortical lesions (median: 2 [range: 1–14] vs 1 [0–1], accuracy/specificity/sensitivity: 84/90/77%, $p = 0.002$) and white matter lesions (mean: 39.07 [± 25.8] vs 9.5 [± 14], accuracy/specificity/sensitivity: 78/84/73%, $p = 0.001$). The combination of higher proportion of CVS, cortical lesions, and optic nerve magnetization transfer ratio reached the highest accuracy in distinguishing RRMS from AQP4-NMOSD (accuracy/specificity/sensitivity: 95/92/97%, $p < 0.001$). The most accurate measures favoring RRMS over MOGAD were white matter lesions (39.07 [± 25.8] vs 1 [± 2.3], accuracy/specificity/sensitivity: 94/94/93%, $p = 0.006$), followed by cortical lesions (2 [1–14] vs 1 [0–1], accuracy/specificity/sensitivity: 84/97/71%, $p = 0.004$), and retinal nerve fiber layer thickness (RNFL) (mean: 87.54 [± 13.83] vs 75.54 [± 20.33], accuracy/specificity/sensitivity: 80/79/81%, $p = 0.009$). Higher cortical lesion number

MORE ONLINE

Class of Evidence

Criteria for rating therapeutic and diagnostic studies

[NPublications.org/coe](https://npublications.org/coe)

CME Course

[NPublications.org/cmelist](https://npublications.org/cmelist)

From the Department of Neuroinflammation (R.C., F.P.C., C.T., A.B., W.B., F.D.A., I.D.L.P., F.G., L.H., L.M., A.T., M.Y., A.T.T., Y.H.R.C.P.C.H., F.B., O.C.), Queen Square MS Centre, UCL Queen Square Institute of Neurology, Faculty of Brain Science, University College of London; Department of Medicine (R.C.), Surgery and Neuroscience, University of Siena, Italy; Department of Medical Physics and Biomedical Engineering (F.P.C., B.K., F.B.), Centre for Medical Imaging Computing, University College of London; Universitat Oberta de Catalunya (F.P.C.), Barcelona, Spain; MS Centre of Catalonia (Cemcat) (C.T.), Vall d'Hebron Institute of Research, Spain; Radiomics Group (F.G.), Vall d'Hebron Institute of Oncology, Vall d'Hebron Barcelona Barcelona, Spain; Department of Biomedical Imaging and Image Guided Therapy (L.H.), Medical University of Vienna, Austria; NMO Clinical Service at the Walton Centre (A.J.), Liverpool, United Kingdom; Division of Multiple Sclerosis and Autoimmune Neurology (A.J.), Neurological Institute, Cleveland Clinic Abu Dhabi, United Arab Emirates; Division of Brain Sciences (R.S.N.), Department of Medicine, Imperial College London; National Institute for Health Research (NIHR) (A.T., F.B., O.C.), University College London Hospitals (UCLH), Biomedical Research Centre; and Department of Radiology and Nuclear Medicine (F.B.), Amsterdam University Medical Centre, the Netherlands.

Go to [Neurology.org/N](https://neurology.org/N) for full disclosures. Funding information and disclosures deemed relevant by the authors, if any, are provided at the end of the article.

The Article Processing Charge was funded by University College London.

This is an open access article distributed under the terms of the Creative Commons Attribution License 4.0 (CC BY), which permits unrestricted use, distribution, and reproduction in any medium, provided the original work is properly cited.

Glossary

9-HPT = 9-hole peg test; **Ab** = antibody; **AQP4-NMOSD** = aquaporin-4 antibody–positive neuromyelitis optica spectrum disorder; **AUC** = area under the curve; **CBA** = cell-based assay; **CSA** = cross-sectional area; **CVS** = central vein sign; **DTI** = diffusion tensor imaging; **EDSS** = Expanded Disability Status Scale; **GCIPL** = ganglion cell–inner plexiform layer; **MOGAD** = myelin oligodendrocyte glycoprotein antibody–associated disease; **MTR** = magnetization transfer ratio; **OCT** = optical coherence tomography; **RC** = regression coefficient; **RRMS** = relapsing–remitting multiple sclerosis; **SWI** = susceptibility-weighted imaging; **TWT** = timed 25-foot walk test.

combined with higher RNFL thickness best differentiated RRMS from MOGAD (accuracy/specificity/sensitivity: 84/92/77%, $p < 0.001$).

Discussion

Cortical lesions, CVS, and optic nerve markers achieve a high accuracy in distinguishing RRMS from AQP4-NMOSD and MOGAD. This information may be useful in clinical practice, especially outside the acute phase and when serologic testing is ambiguous or not promptly available.

Classification of Evidence

This study provides Class II evidence that selected conventional and advanced brain, cord, and optic nerve MRI and OCT markers distinguish adult patients with RRMS from AQP4-NMOSD and MOGAD.

Multiple sclerosis (MS) has a wide range of clinical and imaging manifestations, which overlap with those of neuromyelitis optica spectrum disorders (NMOSDs) and myelin oligodendrocyte glycoprotein antibody–associated disease (MOGAD).¹ Serologic testing of aquaporin-4 (AQP4) antibody (Ab) and MOG–Ab with cell-based assays (CBAs) has high specificity.^{2,3} However, these assays are not widely available and may have variable sensitivity,⁴ leading to false-negative results.⁵ When patients are tested indiscriminately, false-positive MOG–Ab results are seen in 28% of cases.⁶ In addition, antibody levels may fluctuate, and outside an acute event they may be negative in up to 57% of patients with MOGAD⁷ and decline up to become negative in the remission phase of NMOSD.^{8,9} When serologic testing is unavailable or ambiguous, or a false-negative serologic result is suspected, MRI can be of value to support the differential diagnosis.

Differences in patterns of brain and spinal cord lesions between relapsing–remitting MS (RRMS), AQP4 antibody–positive neuromyelitis optica spectrum disorder (AQP4-NMOSD), and MOGAD have been described.^{10,11} In RRMS, white matter lesions tend to affect specific brain regions, such as the periventricular and juxtacortical white matter, the corpus callosum, and the infratentorial areas,¹² whereas in AQP4-NMOSD, brain abnormalities are frequently located in areas with high AQP4 expression (e.g., periependymal lesions surrounding the ventricles or involving corticospinal tracts).¹³ In adult MOGAD, brain MRI can be unremarkable or show large, ill-defined or defined lesions, mostly located in the deep gray matter and the cerebellar peduncles.¹⁴ Longitudinally extensive transverse myelitis is the hallmark of AQP4-NMOSD with predilection for the cervical cord, whereas in MS, multiple, short-segment lesions are common, mostly located in the cervical cord. In MOGAD, cord lesions often

affect the lower thoracic cord and conus and tend to be longitudinally extensive in the acute stage.¹⁵ Imaging features, which are very suggestive of a specific disease, may not be seen anymore in the nonacute phase; this is common in patients with MOGAD.¹⁶ In addition, the approach of reaching a diagnosis of 1 of these 3 diseases on the basis of typical MRI features alone (or in combination) is not standardized.¹⁷

With regard to advanced MRI markers, cortical lesions are well described as distinctive features of MS,¹⁸ whereas they are rarely seen in AQP4-NMOSD and MOGAD.^{19,20} The central vein sign (CVS) is detectable in a higher percentage of brain lesions in RRMS than AQP4-NMOSD²¹ and MOGAD.²² Gray matter atrophy is seen in MS, but not in NMOSD²³; it is unknown whether gray matter volumes distinguish between RRMS and MOGAD. Previous studies showed a greater cervical cord atrophy in AQP4-NMOSD than in RRMS, but no cord atrophy was detected in MOGAD.^{24,25} Although microstructural damage of the cord in RRMS and AQP4-NMOSD was found using diffusion tensor imaging (DTI), no substantial changes were detected in MOGAD.²⁵

Optic neuritis is a common feature of these 3 diseases. In RRMS, optic nerve lesions on orbital MRI are often unilateral, short, and anterior, whereas in AQP4-NMOSD and MOGAD, they are mostly bilateral and long, although posterior in the former and anterior in the latter.²⁶ Optic nerve atrophy and microstructural damage can be detected with quantitative MRI techniques.²⁷ Magnetization transfer ratio (MTR) of the optic nerve in the different segments of patients with NMOSD has not been assessed, whereas studies in MS showed no definitive results.^{28,29} Optical coherence tomography (OCT)³⁰ has been widely used in MS, demonstrating a

thinner retinal nerve fiber layer (RNFL) in AQP4-NMOSD than MS,³¹ while showing conflicting results when comparing the 3 diseases.³² It is unknown whether the inclusion of optic nerve markers might improve the differentiation between MS and the 2 antibody-mediated diseases in the nonacute phase.

The primary research question of this study is to identify selected conventional and advanced brain, cord, and optic nerve MRI and OCT markers to distinguish adult patients with RRMS from AQP4-NMOSD and MOGAD. We investigated whether MRI characteristics, known to be typical of MS, discriminate between RRMS and the 2 antibody-mediated diseases alone and in combination and whether including optic nerve imaging measures may enhance the accuracy of the discrimination.

Methods

Subjects

Patients older than 18 years with a diagnosis of (1) RRMS according to the 2017 McDonald criteria,¹ (2) AQP4-NMOSD according to the Wingerchuk criteria,³³ or (3) MOGAD (defined as MOG-Ab positivity using CBAs in the context of an acute demyelinating event in patients presenting with a MOGAD phenotype previously described³⁴), seen at the National Hospital for Neurology and Neurosurgery, London, and the NMO Clinical Service at the Walton Centre, Liverpool, between 2014 and 2019, were recruited consecutively. Antibody testing using either live or fixed CBA was performed as part of the clinical evaluation in the local, clinical laboratories. The threshold for serum MOG-Ab CBA positivity was immunoglobulin G1 at 1:20, followed by 1:200 for H&L secondary antibody. To avoid the inclusion of false positives, only patients with a secure positivity without low or borderline autoantibodies results were included. Age- and sex-matched healthy controls were also recruited. Participants were excluded if they had major contraindications to MRI, a neurologic comorbidity, any ophthalmic conditions (such as glaucoma, ocular trauma, or degenerative eye disease), or a relapse in the previous 6 months. Data from a subgroup of these patients have been previously reported.²¹

Clinical Assessment and OCT

At the time of the MRI, patients' disability was assessed using the Expanded Disability Status Scale (EDSS), the timed 25-foot walk test (TWT), the 9-hole peg test (9-HPT), and the Symbol Digit Modalities Test.³⁵ Visual assessments for each eye were performed using high-contrast letter acuity (VA100%) with a retroilluminated Early Treatment Diabetic Retinopathy Study chart at 4 m, and low-contrast letter acuity with a retroilluminated 2.5%, and 1.25% Sloan charts.

Patients and controls underwent peripapillary RNFL and macular volume OCT scanning using Heidelberg Eye Explore 1.10.2.0 (Spectralis version 6.9a, Heidelberg Engineering, Heidelberg, Germany). Peripapillary RNFL and macular ganglion cell–inner plexiform layer (GCIPL) thickness were

extracted. A quality check was performed according to the international OSCAR-IB criteria.³⁶

MRI Data Acquisition and Analysis

All participants underwent a 3T MRI scan at the Queen Square MS Centre, London, using a 32-channel head coil (see protocol details in eTable 1, links.lww.com/WNL/C402). Brain T2 lesions were semi-automatically segmented using JIM v.6.0, whereas cervical cord lesions were manually identified on sagittal T2-weighted and axial FFE scans.

For brain tissue parcellation, we used the geodesic information flows method,³⁷ after an automated T1 brain lesion–filling technique.³⁸ The fractional volumes of whole brain, white matter, gray matter, and deep gray matter relative to total intracranial volume were calculated. Cortical lesions were manually identified on Phase Sensitive Inversion Recovery images and scored as leukocortical or intracortical³⁹ by consensus between 2 raters (R.C. and L.H.) and a senior neuroradiologist (F.B.), who reviewed the cases of disagreement.

For the CVS analysis, the T2-weighted images were affine coregistered to the susceptibility-weighted imaging (SWI) using a symmetric and inverse-consistent approach. The identification of the CVS (indicating the presence of a central vessel, predominantly veins and venules, in MS plaques) was obtained on SWI with the fully blinded analysis previously described²¹ and following the NAIMS criteria.⁴⁰ The proportion of lesions with the CVS out of the total number of lesions was reported. The presence of the CVS was based on the consensus between 2 raters (R.C. and L.H.). The mean cross-sectional area (CSA) of the cord was calculated at C2–C3, using the active surface model (JIM v.6.0).⁴¹

Diffusion-weighted images were processed using FMRIB Software Library and the SCT (FMRIB Software Library v.0.5).^{42,43} The mean values of diffusion metrics within the whole cord were calculated (eFigure 1, links.lww.com/WNL/C402). Magnetization transfer imaging acquisition was performed separately for each eye; the mean MTR values in the whole optic nerve and in the intraorbital, intracanalicular, intracranial segments were obtained (eFigure 2, links.lww.com/WNL/C402).

Raters worked independently, blinded to clinical data; they had a good interrater agreement (Cohen kappa coefficients $\geq 92\%$). During the study, a major MRI system upgrade took place (new scanner software, from release 3 to 5; new hardware, from Philips Achieva to Ingenia-CX), which was considered in the statistical analysis.

Statistical Analysis

Age, sex, clinical, and lesion characteristics were compared between RRMS, AQP4-NMOSD, MOGAD, and healthy control groups using the χ^2 test, linear regression, Mann-Whitney *U* tests, or mixed-effect regression models, depending on the nature of the variable.

The analyses for this study were then divided into the following 2 parts:

1. Differences in brain, cervical cord, and optic nerve measures between diseases and their association with clinical measures

Multiple linear regression models were fitted to evaluate differences in brain and cord MRI metrics between groups and their associations with clinical measures. The following analyses were performed: (1) estimation of differences in brain and cord MRI measures (lesions, brain parenchymal fraction, white matter fraction, gray matter fraction, deep gray matter fraction, CSA, and DTI metrics) between the 3 patient groups and controls, where MRI measures were the dependent variables and patient group the explanatory variable, and (2) assessment of correlations between MRI metrics, and clinical measures in each patient group separately, where clinical measures were the dependent variables (one at a time) and MRI metrics the explanatory variables.

Random-intercept mixed-effects regression models were used to assess differences between patient groups in optic nerve metrics (visual acuity, average RNFL and GCIPL thickness, and average MTR of the whole optic nerve and each segment) between patient groups and between patients and controls, with a group indicator as the main covariate. Multiple mixed-effect regressions were used to assess correlations between optic nerve metrics different between patients and controls and clinical measures in each group. These models enabled us to perform the analyses considering that the observations corresponding to each pair of eyes were correlated and belonged to the same subject.

2. Identifying imaging markers that discriminate between diseases

To identify the MRI and OCT variables discriminating between diseases, the variables that showed significant differences between any disease group pair were entered into forward stepwise logistic regression models. First, we ran univariable logistic regression analyses, with patient group as the dependent variable and MRI measures as covariates, one at a time. For optic nerve measures, the average between the 2 eyes was used. To select the best set of predictors, each imaging measure was added individually to a model already adjusted for age, sex, and upgrade. If these imaging measures one at a time were significant, were kept for the next stage, added sequentially to the basic model and kept if significant. The order of this addition was determined by the individual accuracy of the measures. If 2 variables had individually the same accuracy, the variable with the lowest Bayesian information criterion was chosen first. From all models, we obtained the OR of having one disease vs another (i.e., RRMS vs AQP4-NMOSD, RRMS vs

MOGAD, and AQP4-NMOSD vs MOGAD), the accuracy, and the area under the curve (AUC) receiver operating characteristic curve.

In each group, for each imaging predictor, the best cutoff (i.e., the value associated with the highest accuracy) that predicted the outcome (e.g., a diagnosis of RRMS vs AQP4-NMOSD or MOGAD) was calculated.

All the analyses were corrected for age, sex, and upgrade of the scanner. Other potential confounders, such as disease duration, presence of brain or cervical cord lesions and atrophy measures in the brain and the spinal cord, and number of optic neuritis, were also considered, as appropriate.

Analyses were performed using Stata 15.1 software (Stata Corporation, College Station, TX, USA). Statistical significance was considered when p values were <0.01 .

Data Availability

Anonymized data not published within this article will be made available by request from any qualified investigator.

Standard Protocol Approvals, Registrations, and Patient Consents

Written informed consent was obtained from all participants. The study was approved by the National Research Ethics Service Committee London Bloomsbury and complied with the Data Protection Act 2018.

Results

Participant Characteristics

A total of 91 patients (31 RRMS, 30 AQP4-NMOSD, and 30 MOGAD) and 34 healthy controls were included in the study (the flowchart of patients is given in eFigure 3, links.lww.com/WNL/C402). Thirty (100%) patients with AQP4-NMOSD and 25 (83%) patients with MOGAD were tested using live CBAs, whereas the remaining using fixed assays. Patients with AQP4-NMOSD had the highest EDSS score and the worst high- and low-contrast visual acuity, whereas patients with MOGAD were the youngest and had the shortest disease duration (all $p < 0.001$). A relapsing disease course was reported in 87% patients with AQP4-NMOSD and 67% patients with MOGAD. The most common clinical presentations at onset in the 2 antibody-mediated diseases were optic neuritis and transverse myelitis (Table 1). Details about MOG-Ab testing timing are provided in eTable 2 (links.lww.com/WNL/C402).

Differences in Brain, Cervical Cord, and Optic Nerve MRI and OCT Measures Between the 3 Diseases

Differences between diseases are summarized in Table 2. Brain white matter lesions were detected in 100% of patients with RRMS, 83% of patients with AQP4-NMOSD, and 27% of patients with MOGAD. The mean number and volume of lesions

Table 1 Demographic and Clinical Characteristics of Patients With RRMS, AQP4-NMOSD, and MOGAD and Healthy Controls

	RRMS	AQP4-NMOSD	MOGAD	Healthy controls
No. of participants	31	30	30	34
Sex (M/F)	12/19	6/24	10/20	10/24
Age at MRI, y, mean (±SD)	45.7 (±11.8)	49.4 (±12.2)	36.9 (±16.7) ^a	34.7 (±11.8)
Age at onset, y, mean (±SD)	34.9 (±9.9)	40.6 (±12.9)	31.7 (±17.9)	na
Disease duration (i.e. time from onset to MRI), y, mean (±SD)	10.9 (±6.8) ^b	8.9 (±8.1)	5.3 (±5.5)	na
EDSS score, median (range)	2 (1–7.5)	4.5 (1.5–6.5) ^c	2 (1–6.5) ^a	na
TWT, z-score, mean (±SD)	−0.60 (±3.83)	−1.04 (±3.88)	0.27 (±0.61)	na
9-HPT, z-score, mean (±SD)	0.21 (±0.93)	−0.26 (±1.26)	0.02 (±0.99)	na
SDMT, mean (±SD)	51.86 (±8.64)	47.48 (±12.56)	54.41 (±16.32)	na
VA 100%, logMAR, mean (±SD)	0.02 (±0.28)	0.38 (±0.60) ^d	0.18 (±0.28)	na
Sloan 25, n. letter, mean (±SD)	16.85 (±13.17)	9.30 (±12.10) ^d	8.57 (±10.56) ^e	na
Sloan 125, n. letter, mean (±SD)	13.92 (±12.06)	8.71 (±11.78)	9.95 (±11.98)	na
Phenotype at onset, number (%) patients				na
Unilateral ON	6 (19%)	16 (53%)	11 (37%)	
Bilateral ON	0	0	8 (27%)	
Isolated TM	0	6 (20%)	5 (17%)	
ON + TM	0	1 (3%)	2 (6%)	
ADEM/ADEM-like	0	0	4 (13%)	
Others	25 (81%)	7 (24%)	0	
Disease course, number (%) patients				na
Monophasic	0	4 (13%)	10 (33%)	
Relapsing	31 (100%)	26 (87%)	20 (67%)	
CNS involvement during disease course, number (%) patients				na
ON involvement	12 (38.7%)	20 (69.0%)	24 (80%)	
SC involvement	23 (74%)	25 (83%)	17 (57%)	
Brain involvement	31 (100%)	7 (23%)	8 (27%)	
No. of ON, mean (±SD)	0.45 (±0.62)	1.41 (±1.55)	2.83 (±2.90)	na
No. of patients on treatment	30/31 (10: IFN; 8: FGY; 7: GA; 5: NAT)	27/30 (16: AZA; 6: RIT; 1: CP; 4: MMF)	15/30 (4: AZA; 11: MMF)	na

Abbreviations: 9-HPT = 9-hole peg test; ADEM = acute disseminated encephalomyelitis; AQP4-NMOSD = aquaporin-4 antibody–positive neuromyelitis optica spectrum disorder; AZA = azathioprine; CP = cyclophosphamide; EDSS = Expanded Disability Status Scale; GA = glatiramer acetate; IFN = interferon; MMF = mycophenolate mofetil; MOGAD = myelin oligodendrocyte glycoprotein antibody–associated disease; LL = lower limbs; na = not available; NAT = natalizumab; ON = optic neuritis; RIT = rituximab; RRMS = relapsing–remitting multiple sclerosis; SDMT = Symbol Digit Modalities Test; TM = transverse myelitis; TWT = 25-foot timed walk test; UL = upper limbs; VA = visual acuity.

The 9-HPT and TWT scorers were converted to z-scores, using published age-matched norms.³⁵

ON involvement was defined as subacute monocular visual loss associated with pain during eye movement with objective evidence of an optic neuropathy. The number of ON was calculated separately for each eye of each patient. The number reported in the table refers to the sum of events for patient.

^a $p < 0.01$, obtained using linear regression to compare MOGAD with AQP4-NMOSD.

^b $p < 0.01$, obtained using linear regression to compare RRMS with MOGAD.

^c $p < 0.01$, obtained using linear regression to compare RRMS with AQP4-NMOSD.

^d $p < 0.01$, obtained using mixed effect to compare RRMS with AQP4-NMOSD.

^e $p < 0.01$, obtained using mixed effect to compare RRMS with MOGAD.

Table 2 Results Obtained From Brain, Cervical Cord, and Optic Nerve Conventional and Advanced Imaging Metrics in RRMS, AQP4-NMOSD, MOGAD, and Healthy Controls and Comparisons Between Disease Groups

	Mean (\pm SD)				RRMS vs AQP4-NMOSD			RRMS vs MOGAD			AQP4-NMOSD vs MOGAD		
	RRMS	AQP4-NMOSD	MOGAD	Healthy controls	RC	95% CI	<i>P</i> Value	RC	95% CI	<i>P</i> Value	RC	95% CI	<i>P</i> Value
Brain^a													
Number (%) of patients with brain white matter lesions	31/31 (100%)	25/30 (83%)	8/30 (27%)	5/30 (17%)	0.184	0.037 to 0.331	0.014^c	0.804	0.615 to 0.992	<0.001^c	0.544	0.273 to 0.817	<0.001^c
No. of white matter lesions per participant, mean (\pmSD)^d	39.07 (\pm 25.82)	9.50 (\pm 14.04)	1 (\pm 2.30)	0.35 (\pm 1.09)	30.771	19.519 to 42.024	<0.001^c	38.756	27.153 to 50.359	<0.001^c	6.05	11.70 to 23.79	0.490
Volume of brain white matter lesions, mean (\pmSD), mm^{3d}	9,746.29 (\pm 9,484.83)	2,262.82 (\pm 4,542.15)	2,524.10 (\pm 9,998.94)	272.65 (\pm 800.00)	7,231.384	3,471.519 to 10,991.250	<0.001^c	8,620.388	2,491.728 to 14,749.050	0.007^c	1,403.949	-3,649.550 to 6,457.448	0.580
Brain parenchymal fraction	0.745 (\pm 0.014)	0.752 (\pm 0.011)	0.756 (\pm 0.019)	0.763 (\pm 0.010)	-0.011	-0.016 to 0.004	0.005^c	-0.006	-0.015 to 0.004	0.229	0.003	-0.006 to -0.019	0.548
Gray matter fraction	0.440 (\pm 0.010)	0.441 (\pm 0.012)	0.451 (\pm 0.017)	0.451 (\pm 0.011)	-0.002	-0.007 to 0.003	0.402	-0.005	-0.013 to 0.002	0.142	-0.003	0.010 to 0.005	0.468
Deep gray matter fraction	0.024 (0.001)	0.025 (0.001)	0.026 (0.001)	0.026 (0.001)	-0.001	-0.002 to -0.005	0.001^c	-0.002	-0.003 to -0.001	<0.001^c	-0.001	-0.002 to 0.002	0.118
White matter fraction	0.305 (\pm 0.012)	0.311 (\pm 0.012)	0.305 (\pm 0.014)	0.312 (\pm 0.012)	-0.008	-0.015 to -0.002	0.017	-0.003	-0.009 to 0.008	0.925	0.005	-0.003 to 0.014	0.204
Number (%) of patients with cortical lesions	22 (73%)	1/29 (4%)	1/30 (3%)	1/30 (3%)	0.717	0.538 to 0.897	<0.001^c	0.694	0.488 to 0.900	<0.001^c	0.038	-0.079 to 0.157	0.515
No. of cortical lesions per participant, median (range)	2 (1-14)	1 (0-1)	1 (0-1)	0	2.299	1.107 to 3.491	<0.001^c	2.310	0.915 to 3.705	0.001^c	0.038	-0.079 to 0.157	0.515
Proportion of lesions with CVS/total no. of lesions, n (%) (range)	986/1,177 (84%) 25-100%	94/285 (33%) 0-100% ^e	21/27 (78%) 0-100% ^f	0	44.724	34.650 to 54.799	<0.001^c	14.905	-12.295 to 42.105	0.272	-31.830	-69.194 to 5.533	0.092
No. of white matter lesions with CVS per participant, mean (\pmSD)	32.9 (\pm 21.7)	3.1 (\pm 4.2)	0.8 (\pm 1.9)	0	27.447	17.819 to 37.075	<0.001^c	26.545	5.428 to 47.662	0.015	-0.891	-4.840 to 3.057	0.647
Cervical cord^a													
Number (%) of patients with at least 1 cervical cord lesion	17/31 (55%)	12/30 (40%)	1/28 (4%)	0	0.117	-0.148 to 0.381	0.381	0.537	0.302 to 0.771	<0.001^c	0.447	0.212 to 0.684	0.001^c
CSA, mm²	75.50(\pm 10.67)	76.07 (\pm 10.92)	78.52 (\pm 8.70)	84.33 (\pm 7.39)	-1.498	-7.303 to 4.307	0.607	-3.400	-9.799 to 2.979	0.290	-4.306	-11.018 to 2.405	0.204
Cord FA	0.65 (\pm 0.03)	0.62 (\pm 0.07)	0.67 (\pm 0.05)	0.67 (\pm 0.05)	0.022	-0.008 to 0.052	0.141	-0.022	-0.050 to 0.005	0.112	-0.046	-0.088 to -0.004	0.032

Continued

Table 2 Results Obtained From Brain, Cervical Cord, and Optic Nerve Conventional and Advanced Imaging Metrics in RRMS, AQP4-NMOSD, MOGAD, and Healthy Controls and Comparisons Between Disease Groups (*continued*)

	Mean (\pm SD)				RRMS vs AQP4-NMOSD			RRMS vs MOGAD			AQP4-NMOSD vs MOGAD		
	RRMS	AQP4-NMOSD	MOGAD	Healthy controls	RC	95% CI	<i>p</i> Value	RC	95% CI	<i>p</i> Value	RC	95% CI	<i>p</i> Value
Cord MD, $\mu\text{m}^2/\text{sec}$	1.06 (\pm 0.07)	1.11 (\pm 0.13)	1.04 (\pm 0.11)	1.07 (\pm 0.09)	-0.047	-0.105 to 0.012	0.117	0.038	-0.019 to 0.095	0.189	0.094	0.013 to 0.175	0.024 ^c
Cord RD $\mu\text{m}^2/\text{sec}$	0.61 (\pm 0.08)	0.67 (\pm 0.16)	0.59 (\pm 0.11)	0.62 (\pm 0.13)	-0.058	-0.126 to 0.099	0.093	0.038	-0.022 to 0.098	0.209	0.102	0.008 to 0.196	0.033 ^c
Cord AD $\mu\text{m}^2/\text{sec}$	1.96 (\pm 0.11)	1.98 (\pm 0.11)	1.94 (\pm 0.13)	2.02 (\pm 0.11)	-0.024	-0.082 to 0.034	0.412	0.035	-0.037 to 0.107	0.331	0.075	-0.001 to 0.150	0.053
Optic nerve^b													
RNFL thickness, mean (\pmSD), μm	87.54 (\pm 13.83)	82.41 (\pm 22.54)	73.54 (\pm 20.33)	100.27 (\pm 10.91)	7.001	-2.609 to 12.610	0.153	12.911	3.288 to 22.594	0.009	5.911	-4.540 to 16.361	0.268
GCIPL thickness, mean (\pmSD), μm	87.03 (\pm 12.33)	73.14 (\pm 19.68)	75.26 (\pm 16.39)	93.65 (\pm 11.40)	13.196	3.562 to 22.831	0.007^c	12.220	2.350 to 22.091	0.015	-0.976	-10.528 to 8.575	0.841
MTR whole optic nerve, mean (\pmSD), a.u.	33.57 (\pm 3.35)	31.40 (\pm 4.06)	30.31 (\pm 3.63)	34.07 (\pm 3.14)	2.250	0.688 to 3.811	0.005^c	3.021	1.276 to 4.765	0.001^c	0.771	-1.035 to 2.578	0.403
MTR intraorbital segment, mean (\pmSD), a.u.	32.37 (\pm 3.56)	28.78 (\pm 5.57)	27.91 (\pm 5.34)	31.67 (\pm 4.17)	3.777	1.688 to 5.865	<0.001^c	3.715	1.382 to 6.048	0.002^c	-0.062	-2.477 to 2.352	0.960
MTR intracranial segment, mean (\pmSD), a.u.	34.12 (\pm 4.99)	31.90 (\pm 6.05)	31.73 (\pm 4.85)	35.50 (\pm 4.72)	1.232	-0.887 to 3.351	0.254	2.387	0.014 to 4.759	0.049	1.154	-1.304 to 3.613	0.357
MTR intracranial segment, mean (\pmSD), a.u.	34.24 (\pm 3.94)	32.50 (\pm 4.23)	31.30 (\pm 4.11)	35.05 (\pm 4.35)	1.768	-0.010 to 3.547	0.051	2.919	0.931 to 4.908	0.004^c	1.151	-0.909 to 3.211	0.273

Abbreviations: AD = axial diffusivity; AQP4-NMOSD = aquaporin-4 antibody-positive neuromyelitis optica spectrum disorder; a.u. = arbitrary units; CLs = cortical lesions; CSA = cross-sectional area; CVS = central vein sign; FA = fractional anisotropy; GCIPL = ganglion cell-inner plexiform layer; MD = mean diffusivity; MOGAD = myelin oligodendrocyte glycoprotein antibody-associated disease; MTR = magnetization transfer ratio; RC = regression coefficient; RD = radial diffusivity; RNFL = retinal nerve fiber layer; RRMS = relapsing-remitting multiple sclerosis; SWI = susceptibility-weighted imaging.

Significant *p* values (<0.01) are in bold. The analysis was corrected for sex, age, and upgrade of the scanner.

^a Using linear regression models.

^b Using mixed-effects models.

^c Significances persist when correcting for sex, age, upgrade of the scanner, and disease duration.

^d Considering all patients.

^e One patient had only 1 lesion, and this lesion showed the CVS (resulting in 100%).

^f One patient had only 1 lesion, and this lesion did not show the CVS (resulting in 0%).

Figure 1 Differences in Brain and Cervical Cord Measures Between RRMS, AQP4-NMOSD, MOGAD, and Healthy Controls



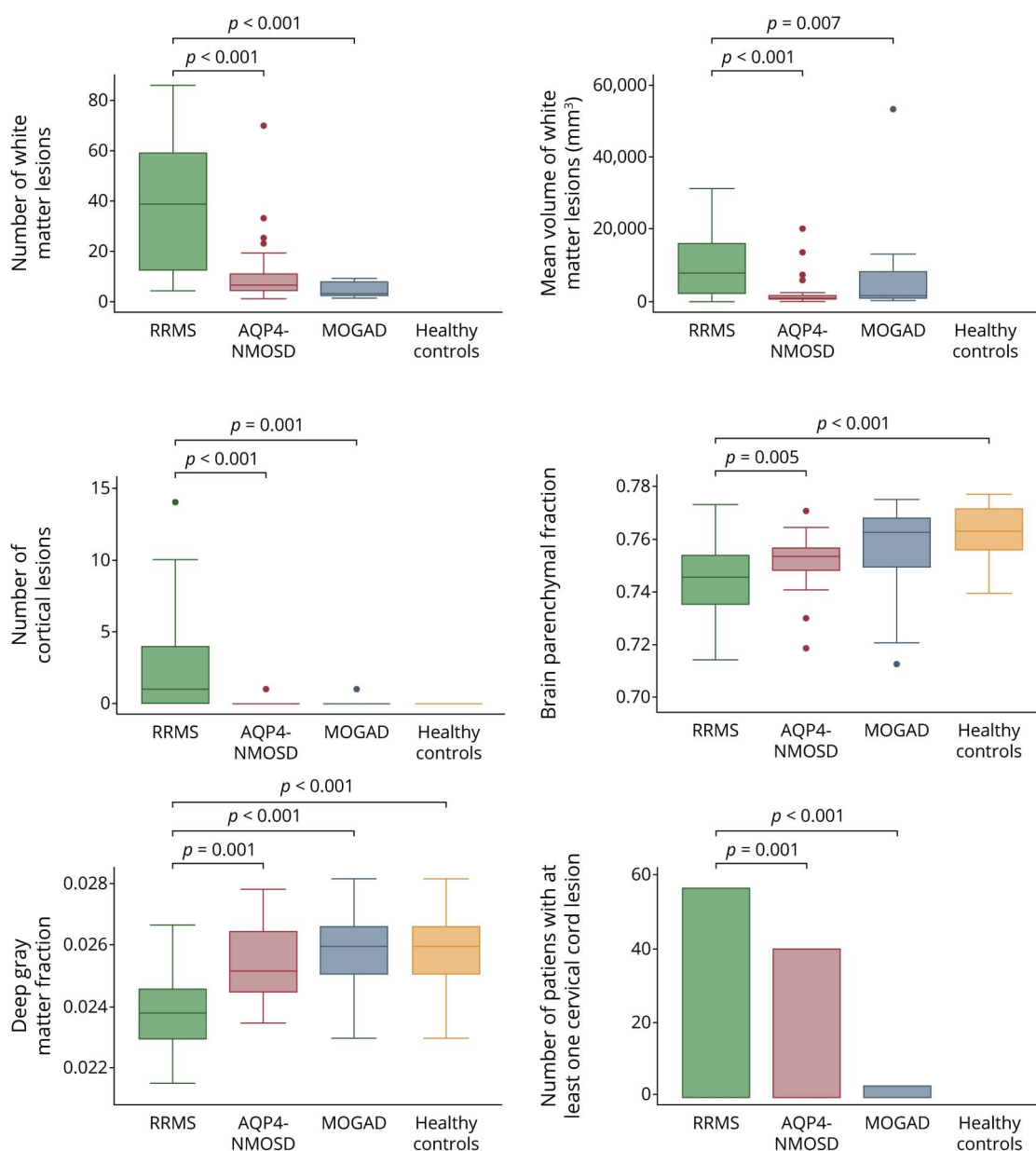

The boxplots show a lower number and volume of lesions and a higher degree of atrophy in patients with RRMS than patients with AQP4-NMOSD and MOGAD and healthy controls. AQP4-NMOSD = aquaporin-4 antibody-positive neuromyelitis optica spectrum disorder; MOGAD = myelin oligodendrocyte glycoprotein antibody-associated disease; RRMS = relapsing-remitting multiple sclerosis.

were higher in RRMS than AQP4-NMOSD ($p < 0.001$) and MOGAD ($p < 0.001$ and $p = 0.007$). No difference in the brain lesion number or volume between AQP4-NMOSD and MOGAD was identified (Figure 1). The presence of at least 1 cervical cord lesion was more common in RRMS (55% of the cases) than AQP4-NMOSD (40%) and MOGAD (4%) ($p < 0.001$).

Patients with RRMS showed lower brain parenchymal fraction, white matter fraction, and deep gray matter fraction than healthy controls ($p < 0.001$, $p = 0.009$, and $p < 0.001$, respectively), lower brain parenchymal fraction and deep gray

matter fraction than AQP4-NMOSD ($p = 0.005$ and $p = 0.001$, respectively), and lower deep gray matter fraction than MOGAD ($p < 0.001$). Patients with MOGAD did not differ from healthy controls and from AQP4-NMOSD.

Cortical lesions were detected in 73% of patients with MS, 4% of patients with AQP4-NMOSD, and 3% of patients with MOGAD. There were a higher number of cortical lesions in RRMS (total of 74: 40 leukocortical and 34 intracortical, with a median of 2 lesions per patient) than AQP4-NMOSD (only 1 leukocortical lesion in 1 patient) and MOGAD (only 1 intracortical lesion in 1 patient) (Figure 2).

Figure 2 Examples of Cortical Lesions Seen on Phase-Sensitive Inversion Recovery (PSIR) Images and Lesions With and Without the Central Vein Sign (CVS) on Susceptibility-Weighted Imaging (SWI) in RRMS, AQP4-NMOSD, and MOGAD



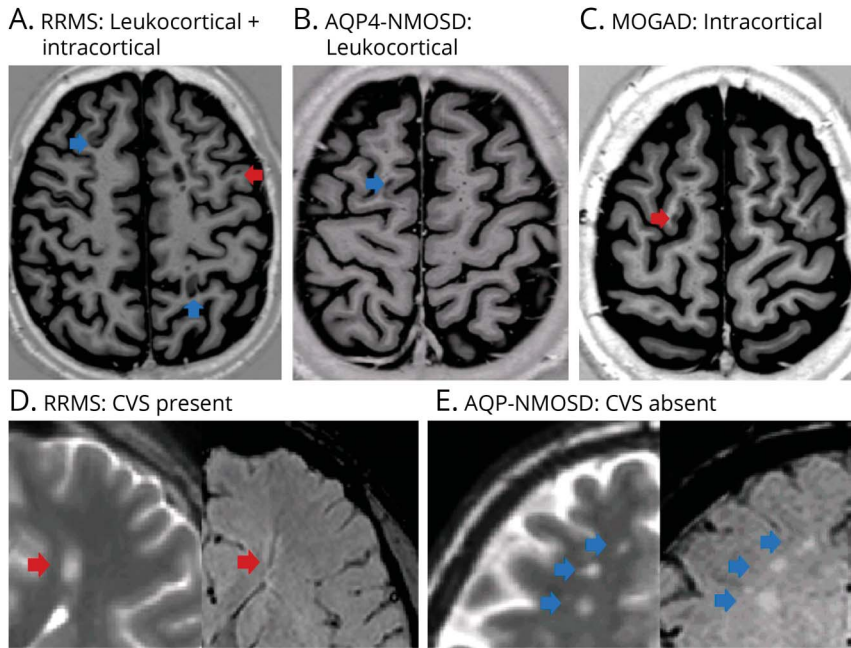

In the upper figures, PSIR imaging showing lesions located exclusively in the cortex (intracortical, red arrow) or within the cortex and adjacent juxtacortical white matter (leukocortical, blue arrow) in RRMS, AQP4-NMOSD, and MOGAD. Intracortical and leukocortical lesions were detected in patients with RRMS (A), whereas 1 leukocortical lesion in 1 patient with AQP4-NMOSD (B) and 1 intracortical lesion in 1 patient with MOGAD (C) were found. In the lower figures, T2 and corresponding SWI of deep white matter lesions with (red arrow) or without (blue arrow) CVS in RRMS and AQP4-NMOSD. The dark vein was located centrally in a lesion in an RRMS patient (D), while it was absent in three lesions in an AQP4-NMOSD patient (E). AQP4-NMOSD = aquaporin-4 antibody-positive neuromyelitis optica spectrum disorder; MOGAD = myelin oligodendrocyte glycoprotein antibody-associated disease; RRMS = relapsing-remitting multiple sclerosis.

Figure 3 Central Vein Sign (CVS) Detected on Susceptibility-Weighted Imaging (SWI) in the Patient Groups



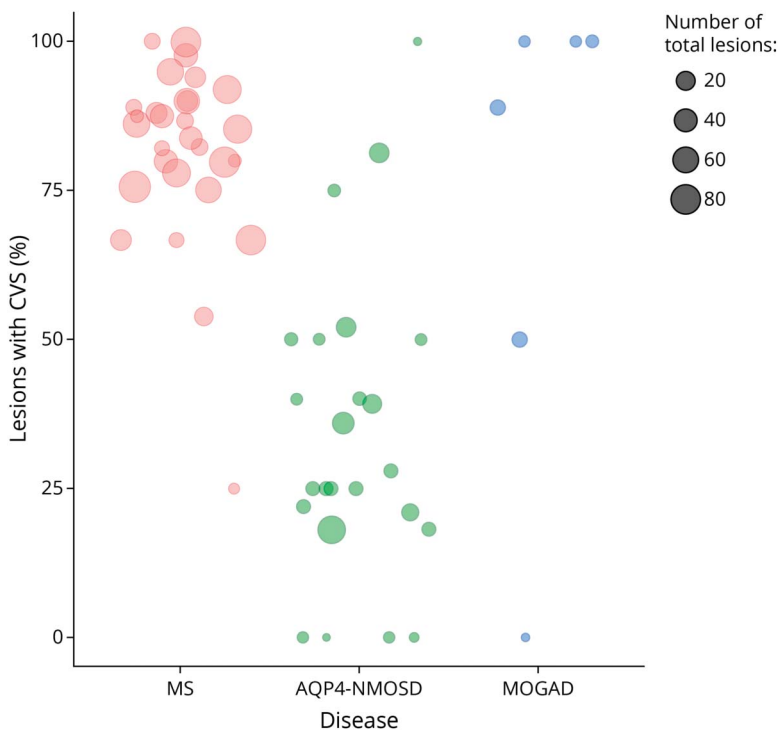

The scatterplot shows the proportion of lesions with CVS (out of the total number of lesions) for each patient in the 3 diseases (orange = RRMS, green = AQP4-NMOSD, and blue = MOGAD). Patients without brain lesions are not displayed. Two of 8 patients with MOGAD were excluded from the rating (1 for poor SWI quality and 1 for extensive, confluent PD/T2 abnormalities). Note: 100% means that all lesions assessed showed the CVS. MOGAD = myelin oligodendrocyte glycoprotein antibody-associated disease; RRMS = relapsing-remitting multiple sclerosis.

The CVS within white matter lesions on SWI was observed in 100% of patients with RRMS, 70% of patients with AQP4-NMOSD, and 17% of patients with MOGAD. The proportion of lesions with the CVS was higher in RRMS (84%) than AQP4-NMOSD (33%) but did not differ between AQP4-NMOSD and MOGAD (Figures 2 and 3).

Both patients with RRMS and AQP4-NMOSD showed smaller cervical cord CSA than healthy controls ($p = 0.001$ and $p = 0.003$, respectively), whereas patients with MOGAD did not show cervical cord atrophy. Patients with AQP4-NMOSD showed lower fractional anisotropy (FA) than healthy controls (regression coefficient [RC]: -0.043 , 95% CI: -0.71 to -0.014 , $p = 0.003$). No differences were found between RRMS and MOGAD and healthy controls and between the 3 diseases.

All patient groups showed lower RNFL thickness than healthy controls, with the 2 antibody-mediated diseases also showing lower GCIPL than healthy controls (all $p < 0.01$) (eFigure 4, links.lww.com/WNL/C402). When compared with RRMS, GCIPL thickness was lower in AQP4-NMOSD ($p = 0.007$), whereas RNFL thickness was lower in MOGAD ($p = 0.009$). Patients with AQP4-NMOSD and MOGAD showed lower average MTR of the whole optic nerve and the intraorbital segment compared with RRMS and healthy controls (all $p < 0.01$). MOGAD showed lower MTR of the intracranial segments when compared with RRMS and healthy controls. No differences in OCT and optic nerve MTR indices were found between the 2 antibody-mediated diseases.

Association Between Clinical Measures and Imaging Measures

In RRMS, worse 9-HPT z-score was associated with lower brain white matter fraction (RC: 0.07, 95% CI: 0.02 to 0.15, $p = 0.005$) and lower CSA (RC: 0.04, 95% CI: 0.01 to 0.07, $p = 0.007$), and worse high-contrast VA was associated with reduced RNFL thickness (RC: -0.01 , 95% CI: -0.02 to -0.004 , $p = 0.001$). In AQP4-NMOSD, worse EDSS score and TWT z-score were associated with lower cord CSA (RC: -0.08 , 95% CI: -0.14 to -0.03 , $p = 0.006$; RC: 0.24, 95% CI: 0.13 to 0.34, $p < 0.001$, respectively), and worse 9-HPT and greater vibration dysfunction with lower cervical cord FA (RC: 11.74, 95% CI: 6.19 to 17.28, $p < 0.001$; RC: -72.31 , 95% CI: -102.48 to -42.15 , $p < 0.001$, respectively). Worse high-contrast VA was associated with lower average MTR of the whole optic nerve and the intraorbital segment (RC: -0.07 , 95% CI: -0.10 to -0.03 , $p < 0.001$; RC: -0.04 , 95% CI: -0.07 to -0.02 , $p = 0.002$, respectively).

In MOGAD, worse high-contrast VA was associated with reduced RNFL thickness (RC: -0.004 , 95% CI: -0.07 to -0.001 , $p = 0.003$), reduced GCIPL thickness (RC: -0.006 , CI: -0.009 to -0.002 , $p = 0.002$), and lower average MTR of the whole optic nerve and the intraorbital segment (RC: -0.03 , 95% CI: -0.05 to -0.01 , $p = 0.001$; RC: -0.03 , 95% CI: -0.04 to -0.01 , $p < 0.001$, respectively).

MRI and OCT Discriminators Between the 3 Diseases

RRMS vs AQP4-NMOSD

The proportion of lesions with the CVS was the most accurate measure that distinguished RRMS from AQP4-NMOSD (OR: 1.09, 95% CI: 1.05–1.14, accuracy: 91%, specificity: 88%, sensitivity: 93%, AUC: 0.93, $p < 0.001$). This means that for each percentage unit of increase in the proportion of lesions with CVS, there was a 9% increased risk of having RRMS instead of AQP4-NMOSD. The best cutoff value that predicted RRMS was a proportion of lesions with CVS of 54%.

The second most accurate discriminator was cortical lesion number (OR: 32.52, 95% CI: 3.52–300.03, accuracy: 84%, specificity: 90%, sensitivity: 77%, AUC: 0.91, $p = 0.002$), followed by brain white matter lesion number (OR: 1.07, 95% CI: 1.03–1.11, accuracy: 78%, specificity: 84%, sensitivity: 73%, AUC: 0.85, $p = 0.001$), and deep gray matter fraction (OR: 0.48, 95% CI: 0.30–0.78, accuracy: 76%, specificity: 79%, sensitivity: 73%, AUC: 0.80, $p = 0.003$). The best cutoff values that predicted RRMS were a number of cortical lesions of 1 and of brain white matter lesion of 11.

The last 2 significant discriminators were the brain parenchymal fraction (OR: 0.48, 95% CI: 0.28–0.83, accuracy: 66%, specificity: 72%, sensitivity: 60%, AUC: 0.76, $p = 0.008$) and the optic nerve MTR (OR: 1.32, 95% CI: 1.04–1.68, accuracy: 66%, specificity: 60%, sensitivity: 71%, AUC: 0.73, $p = 0.023$). In a multivariable model, the combination of higher proportion of lesions with CVS, higher number of cortical lesions, and higher average MTR of the whole optic nerve achieved the highest accuracy in indicating a diagnosis of RRMS rather than AQP4-NMOSD (accuracy: 95%, specificity: 92%, sensitivity: 97%, AUC: 0.97, $p < 0.001$) (Table 3).

RRMS vs MOGAD

Brain white matter lesion number was the most accurate MRI measure to predict RRMS rather than MOGAD (OR: 1.89, 95% CI: 1.20–2.99, accuracy: 94%, specificity: 94%, sensitivity: 93%, AUC: 0.99, $p = 0.006$). This means that per each unit of increase in number of lesions, there is an 89% increase in the risk of having RRMS rather than MOGAD. The best cutoff value that predicted RRMS was a number of white matter lesions of 5.

Other measures individually associated with a higher risk of RRMS than MOGAD were a higher number of cortical lesions (OR: 24.68, 95% CI: 2.82–215.65, accuracy: 84%, specificity: 97%, sensitivity: 71%, AUC: 0.87, $p = 0.004$), higher RNFL thickness (OR: 1.06, 95% CI: 1.02–1.12, accuracy: 80%, specificity: 79%, sensitivity: 81%, AUC: 0.83, $p = 0.009$), lower deep gray matter fraction (OR: 0.24, 95% CI: 0.10–0.56, accuracy: 79%, specificity: 71%, sensitivity: 83%, AUC: 0.89, $p = 0.001$), and higher proportion of patients with at least 1 cervical cord lesion (OR: 80.01, 95% CI: 4.03–1,591.84, accuracy: 79%, specificity: 56%, sensitivity:

Table 3 Best Discriminators Between RRMS and AQP4-NMOSD Using Logistic Regression at Patient Level, Corrected for Age, Sex, and Upgrade of the Scanner

MRI measures	RRMS vs AQP4-NMOSD						AUC	BIC	Best cutoff
	OR (95% CI)	p Value ^b	Accuracy (%)	Specificity (%)	Sensitivity (%)				
Individual measures									
Proportion of lesions with CVS	1.09 (1.05 to 1.14)	<0.001	91	88	93	0.93	49.04	54%	
No. of cortical lesions	32.52 (3.52–300.03)	0.002	84	90	77	0.91	60.43	1	
No. of white matter lesions	1.07 (1.03–1.11)	0.001	78	84	73	0.85	69.65	11	
Deep gray matter fraction	0.48 ^c (0.30–0.78)	0.003	76	79	73	0.80	82.81	0.022	
Brain parenchymal fraction	0.48 (0.28–0.83)	0.008	66	72	60	0.76	86.40	0.726	
MTR whole optic nerve ^a	1.32 (1.04–1.68)	0.023	66	60	71	0.73	90.58	31.74 a.u.	
Combination of measures									
Percentage of lesions with CVS + no. of cortical lesions + MTR whole optic nerve ^a	1.07 (1.02–1.12) 31.01 (1.52–634.16) 1.21 (1.02–2.03)	<0.001	95	92	97	0.97	44.78	NA	

Abbreviations: AUC = area under the curve; BIC = Bayesian information criterion; CVS = central vein sign; MTR = magnetization transfer ratio; OR = odd ratio; RRMS = relapsing-remitting multiple sclerosis.

^a For the optic nerve analysis, the average between the 2 eyes for each patient was used.

^b Significances persist when correcting for sex, age, upgrade of the scanner, and disease duration.

^c This OR refers to the analysis for the variable multiplied by 1,000.

90%, AUC: 0.86, $p = 0.004$). The combination of higher number of cortical lesions and higher RNFL thickness achieved the highest accuracy in predicting a diagnosis of RRMS rather than MOGAD (accuracy: 84%, specificity: 92%, sensitivity: 77%, AUC: 0.94, $p < 0.001$) (Table 4).

AQP4-NMOSD vs MOGAD

The presence of at least 1 cervical cord lesion was the only MRI measure, which predicted AQP4-NMOSD than MOGAD (OR: 30.36, 95% CI: 2.15–427.88, accuracy: 71%, specificity: 65%, sensitivity: 76%, AUC: 0.68, $p < 0.001$).

Table 4 Best Discriminators Between RRMS and MOGAD Using Logistic Regression at Patient Level, Corrected for Age, Sex, and Upgrade of the Scanner

MRI measures	RRMS vs MOGAD					AUC	BIC	Best cutoff
	OR (95% CI)	p Value ^b	Accuracy (%)	Specificity (%)	Sensitivity (%)			
Individual measures								
No. of white matter lesions	1.89 (1.20–2.99)	0.006	94	94	93	0.99	26.96	5
No. of cortical lesions	24.68 (2.82–215.65)	0.004	84	97	71	0.87	43.15	1
RNFL ^a	1.06 (1.02–1.12)	0.009	80	79	81	0.83	51.06	88 μm
Deep gray matter fraction	0.24 ^c (0.10–0.56)	0.001	79	71	83	0.89	53.75	0.022
Presence of at least 1 cervical cord lesion	80.01 (4.03–1,591.84)	0.004	79	56	90	0.86	55.79	1
Combination of measures								
No. of cortical lesions+RNFL ^a	23.98 (1.36–422.75) 1.11 (1.02–1.22)	<0.001	84	92	77	0.94	50.52	NA

Abbreviations: AUC = area under the curve; BIC = Bayesian information criterion; MOGAD = myelin oligodendrocyte glycoprotein antibody-associated disease; OR = odd ratio; RRMS = relapsing-remitting multiple sclerosis; RNFL = retinal nerve fiber layer.

^a For the optic nerve analysis, the average between the 2 eyes for each patient was used.

^b Significances persist when correcting for sex, age, upgrade of the scanner, and disease duration.

^c This OR refers to the analysis for the variable multiplied by 1,000.

This study provides Class II evidence that selected conventional and advanced brain, cord, and optic nerve MRI and OCT markers distinguish adult patients with RRMS from AQP4-NMOSD and MOGAD.

Discussion

In this work, we identified differences in brain, cervical cord, and optic nerve involvement between nonacute RRMS, AQP4-NMOSD, and MOGAD patient groups using different imaging modalities. The key findings are as follows: (1) the number of brain cortical and white matter lesions consistently differentiates RRMS from the 2 antibody-mediated diseases, whereas the CVS best discriminates between RRMS and AQP4-NMOSD; (2) MTR of the optic nerve increases the accuracy in differentiating RRMS from AQP4-NMOSD, whereas RNFL thickness discriminates RRMS from MOGAD; and (3) AQP4-NMOSD and MOGAD share more similarities than differences, and the only imaging marker that distinguished these groups was the presence of at least 1 cervical cord lesion. Our findings may be particularly useful in clinical practice to support a clinical diagnosis and exclude an antibody-mediated condition when the antibody testing is unavailable or suboptimal or when there is a suspicion of false-negative/positive serologic testing results.

The most accurate MRI measure that predicted RRMS rather than AQP4-NMOSD was the proportion of lesions with the CVS (84% vs 33%), extending our previous findings²¹ to the wider spectrum of NMOSD. Of interest, the CVS was detected in 78% of lesions in patients with MOGAD, which is twice as much as in AQP4-NMOSD, but it was not able to distinguish between AQP4-NMOSD and MOGAD; these findings extend the results of a previous pilot study using clinical MRI scans in a smaller number of patients.²² A pathologic study has demonstrated that demyelinating plaques in MOGAD may arise around multiple small vessels,⁴⁴ whereas in NMOSD, demyelination is secondary to astrocytic damage, which may occlude the veins, thereby making them undetectable on MRI.⁴⁵

The MRI marker that reached the highest accuracy in separating RRMS from MOGAD was the number of brain white matter lesions, which was also the third most accurate measure that distinguished RRMS from AQP4-NMOSD. In our study, brain MRI lesions were found in a minority of patients with MOGAD (27%), and this can be explained by 2 main factors. First, a sizeable proportion (87%) of patients with MOGAD presented with symptoms suggestive of optic neuritis and myelitis rather than ADEM or focal cortical encephalitis. Second, a complete resolution of brain lesions outside the acute phase is common in MOGAD,⁴⁶ lowering the chance of finding lesions in stable patients. Therefore, our results suggest that in a patient under investigation for a suspected inflammatory demyelinating disorder, a high number of brain white matter lesions points toward a diagnosis of MS rather than MOGAD and AQP4-NMOSD. We

did not look at differences in lesion distribution due to the low number of patients with brain lesions. Further studies with larger cohorts are needed to evaluate whether different lesion locations and shapes may help further discriminate the diseases.

The number of cortical lesions was the second most accurate MRI marker indicating a diagnosis of RRMS rather than AQP4-NMOSD or MOGAD. Although cortical demyelination is typical of MS, up to the point that the presence of cortical lesions has been introduced in the last revision of the MS diagnostic criteria,¹ they are rarely detected in NMOSD.¹⁹ We extended these investigations to patients with MOGAD by demonstrating that cortical lesions are not seen in nonacute patients. This is in disagreement with a neuropathologic study showing subpial demyelination with cortical involvement in MOGAD, similar to that seen in MS.⁴⁴ This discrepancy may be explained by the limited ability of MRI to detect cortical lesions *in vivo*, with the most abundant subpial demyelinating remaining unrecognized,⁴⁷ and/or by the different patient characteristics in the studies. In our cohort, patients had adult-onset MOGAD and presented mostly with an NMOSD-like phenotype rather than ADEM, and none presented with focal cortical encephalitis.⁴⁴

Of interest, we demonstrated that higher MTR of the optic nerve increases the accuracy of the CVS and cortical lesions in discriminating RRMS from AQP4-NMOSD, whereas greater RNFL thickness achieved a high accuracy in differentiating RRMS from MOGAD, alone or in combination with cortical lesions. Notably, this study assessed the discriminative role of optic nerve measures at a patient level, whereas the majority of previous studies comparing the sensitivity of OCT and MRI measures mostly focused on the differences between eyes with and without prior optic neuritis,³⁰ which may underestimate the effect of subclinical optic nerve involvement occurring in the 3 diseases.⁴⁸

We showed that MTR may be a particularly appropriate nonconventional MRI technique to detect differences between NMOSD and RRMS, using an innovative ROI approach as preprocessing, thus reducing the potential bias introduced by eye motion during the scans. However, this technique remains complex, and validation is crucial before developing clinical applications. Beyond nonconventional MRI, our results further support the role of OCT, which can be easily available in clinic, to objectively demonstrate a differential pattern of optic nerve involvement in the nonacute phases of the 3 diseases.

We found that the 2 antibody-mediated diseases were more similar than different in imaging characteristics, and the only marker differentiating them was the presence of at least 1 cervical cord lesion. This is as expected and reflects the differential involvement of the spinal cord across the 3 diseases.¹⁵ By contrast, no conventional cord imaging measure contributed to the differentiation between diseases, despite

showing different patterns of damage. Further studies looking at different cord segments, including sagittal and axial sequences of the thoracolumbar/conus regions, are needed to accurately quantify the overall extent of cord damage in the 3 diseases.

Unlike cervical cord advanced MRI markers, brain atrophy contributed to discriminate between the diseases with a moderate accuracy, which is consistent with a previous study reporting the power of gray matter measures in differentiating MS from NMO using automatic classification algorithms⁴⁹ and highlight the need for an implementation of methodologies for the translation of atrophy measures in clinical practice, as they may facilitate the discrimination between MS and its mimics.⁵⁰

Finally, although in RRMS and AQP4-NMOSD, brain, spinal cord, and optic nerve imaging measures correlated with disability, in MOGAD, we found associations only when considering optic nerve measures. This may be because the outcome measures we used may be not sufficiently sensitive in MOGAD and do not reflect patients' disabilities. More disease-specific outcome measures to MOGAD, sensitive to different disabilities, are needed.

This study has some limitations. First, the lack of availability of scans at disease onset did not allow us to explore the ability of imaging markers to discriminate the diseases at onset. Although we have adjusted the statistical analysis for disease duration, we studied nonacute patients, not at disease presentation. Further studies are required to evaluate whether these imaging parameters are useful to distinguish patients at onset.

Second, some of the discriminating features are already included in the diagnostic criteria for the diseases (i.e., cortical lesions for MS and optic nerve and cervical cord involvement in NMOSD).^{1,33} We have not identified distinguishing brain features between patients with AQP-NMOSD and MOGAD. Nevertheless, we did identify additional markers to differentiate MS from the 2 Ab-mediated diseases (CVS, atrophy, and optic nerve measures), which should be used as part of the diagnostic criteria. Future studies may investigate the added value of these imaging markers for MS diagnosis, considering also clinical and demographic variables.

Third, the cross-sectional design of the study did not allow us to investigate whether the diseases differ in terms of MRI changes over time. A longitudinal analysis may identify differential patterns of inflammation and neurodegeneration that could better separate these diseases and predict the course of each demyelinating disorder.

In conclusion, the combination of presence of cortical lesions, CVS, and changes in optic nerve markers achieves a high accuracy in distinguishing RRMS from AQP4-NMOSD and MOGAD. When, especially outside the acute phase, serologic

testing is unavailable or ambiguous, or a false-negative serologic result is suspected, these markers can be of value to support the differential diagnosis.

Study Funding

The study was funded by the UK MS Society (Grant No.: 917-09) and the National Institute for Health and Care Research (RP-2017-08-ST2-004).

Disclosure

R. Cortese was awarded a MAGNIMS-ECTRIMS fellowship in 2019. F. Prados Carrasco is a nonclinical Guarantors of the Brain fellow. C. Tur is currently being funded by a Junior Leader La Caixa Fellowship. The project that gave rise to these results received the support of a fellowship from the "la Caixa" Foundation (ID 100010434). The fellowship code is LCF/BQ/PI20/11760008. She has also received the 2021 Merck's Award for the Investigation in MS, awarded by the Merck Foundation. In 2015, she received an ECTRIMS Postdoctoral Research Fellowship and has received funding from the UK MS Society. She has also received honoraria from Roche and Novartis. A. Bianchi has nothing to disclose. W. Brownlee has participated in advisory boards and/or received speaker honoraria for Biogen, Celgene, Merck Serono, Mylan, Novartis, Sanofi, and Roche. F. De Angelis and I. De La Paz have nothing to disclose. F. Grussu is currently supported by PREDICT, a study at the Vall d'Hebron Institute of Oncology in Barcelona funded by AstraZeneca. L. Haider was awarded a MAGNIMS-ECTRIMS fellowship in 2019. A. Jacob has nothing to disclose. B. Kanber is supported by the National Institute for Health Research Biomedical Research Centre at University College London Hospitals NHS Foundation Trust and University College London. L. Magnollay has nothing to disclose. R. Nicholas has carried out advisory boards for Biogen, Roche, and Novartis. He is supported by the NIHR Biomedical Research Centre initiative at Imperial College. He has received research funding from UK and National MS societies and PDUK. A. Trip is supported by the NIHR Biomedical Research Centre initiative at UCLH and received honoraria from Biogen, Merck Serono, Novartis, Roche, and Teva for educational activities and advisory boards. M. Yiannakas has nothing to disclose. Ahmed T. Toosy has received speaker honoraria from Biomedica, Sereno Symposia International Foundation, and Bayer and meeting expenses from Biogen Idec and Novartis. He was the UK PI for 2 clinical trials sponsored by MedDay. Yael Hachohen has nothing to disclose. F. Barkhof is supported by the NIHR Biomedical Research Centre initiative at UCLH; he serves on the editorial boards of *Brain*, *European Radiology*, *Journal of Neurology*, *Neurosurgery & Psychiatry*, *Neurology*, *Multiple Sclerosis*, and *Neuroradiology* and serves as consultant for Bayer Schering Pharma, Sanofi-Aventis, Biogen Idec, Teva Pharmaceuticals, Genzyme, Merck Serono, Novartis, Roche, Synthon, Jansen Research, and Lundbeck. O. Ciccarelli received research funding from the NIHR Biomedical Research Centre initiative at UCLH, UK and

National MS Societies, and Rosetrees Trust; she is an Associate Editor for *Neurology*; she acts as a consultant for Novartis and Merck. Go to Neurology.org/N for full disclosures.

Publication History

Received by *Neurology* January 18, 2022. Accepted in final form September 9, 2022. Submitted and externally peer reviewed. The handling editor was Elizabeth Silbermann, MD.

Appendix Authors

Name	Location	Contribution
Rosa Cortese, MD, PhD	Queen Square MS Centre, Department of Neuroinflammation, UCL Queen Square Institute of Neurology, Faculty of Brain Science, University College of London; Department of Medicine, Surgery and Neuroscience, University of Siena, Italy	Drafting/revision of the manuscript for content, including medical writing for content; major role in the acquisition of data; study concept or design; and analysis or interpretation of data
Ferran Prados Carrasco, PhD	Queen Square MS Centre, Department of Neuroinflammation, UCL Queen Square Institute of Neurology, Faculty of Brain Science, University College of London; Centre for Medical Imaging Computing, Department of Medical Physics and Biomedical Engineering, University College of London; Universitat Oberta de Catalunya, Barcelona, Spain	Analysis or interpretation of data
Carmen Tur, MD, PhD	Queen Square MS Centre, Department of Neuroinflammation, UCL Queen Square Institute of Neurology, Faculty of Brain Science, University College of London; MS Centre of Catalonia (Cemcat), Vall d'Hebron Institute of Research, Spain	Analysis or interpretation of data
Alessia Bianchi, MD	Queen Square MS Centre, Department of Neuroinflammation, UCL Queen Square Institute of Neurology, Faculty of Brain Science, University College of London; Universitat Oberta de Catalunya, Barcelona, Spain	Major role in the acquisition of data
Wallace Brownlee, MD, PhD	Queen Square MS Centre, Department of Neuroinflammation, UCL Queen Square Institute of Neurology, Faculty of Brain Science, University College of London	Major role in the acquisition of data
Floriana De Angelis, MD, PhD	Queen Square MS Centre, Department of Neuroinflammation, UCL Queen Square Institute of Neurology, Faculty of Brain Science, University College of London	Major role in the acquisition of data and analysis or interpretation of data

Appendix (continued)

Name	Location	Contribution
Isabel De La Paz, MSc	Queen Square MS Centre, Department of Neuroinflammation, UCL Queen Square Institute of Neurology, Faculty of Brain Science, University College of London	Analysis or interpretation of data
Francesco Grussu, PhD	Queen Square MS Centre, Department of Neuroinflammation, UCL Queen Square Institute of Neurology, Faculty of Brain Science, University College of London; Radiomics Group, Vall d'Hebron Institute of Oncology, Barcelona, Spain	Analysis or interpretation of data
Lukas Haider, MD, PhD	Queen Square MS Centre, Department of Neuroinflammation, UCL Queen Square Institute of Neurology, Faculty of Brain Science, University College of London; Department of Biomedical Imaging and Image Guided Therapy, Medical University of Vienna, Austria	Analysis or interpretation of data
Anu Jacob, MD, PhD	NMO Clinical Service at the Walton Centre, Liverpool, United Kingdom; Division Of Multiple Sclerosis and Autoimmune Neurology, Neurologic Institute, Cleveland Clinic Abu Dhabi, United Arab Emirates	Major role in the acquisition of data
Baris Kanber, PhD	Centre for Medical Imaging Computing, Department of Medical Physics and Biomedical Engineering, University College of London	Analysis or interpretation of data
Lise Magnollay, PhD	Queen Square MS Centre, Department of Neuroinflammation, UCL Queen Square Institute of Neurology, Faculty of Brain Science, University College of London	Major role in the acquisition of data
Richard S. Nicholas, MD, PhD	Division of Brain Sciences, Department of Medicine, Imperial College London	Major role in the acquisition of data
Anand Trip, MD, PhD	Queen Square MS Centre, Department of Neuroinflammation, UCL Queen Square Institute of Neurology, Faculty of Brain Science, University College of London; National Institute for Health Research (NIHR) University College London Hospitals (UCLH) Biomedical Research Centre	Major role in the acquisition of data
Marios Yiannakas, PhD	Queen Square MS Centre, Department of Neuroinflammation, UCL Queen Square Institute of Neurology, Faculty of Brain Science, University College of London	Major role in the acquisition of data

Continued

Appendix (continued)

Name	Location	Contribution
Ahmed T. Toosy, MD, PhD	Queen Square MS Centre, Department of Neuroinflammation, UCL Queen Square Institute of Neurology, Faculty of Brain Science, University College of London;	Major role in the acquisition of data and analysis or interpretation of data
Yael Hacohen, MD, PhD	Queen Square MS Centre, Department of Neuroinflammation, UCL Queen Square Institute of Neurology, Faculty of Brain Science, University College of London;	Major role in the acquisition of data and analysis or interpretation of data
Frederik Barkhof, MD, PhD	Queen Square MS Centre, Department of Neuroinflammation, UCL Queen Square Institute of Neurology, Faculty of Brain Science, University College of London; Centre for Medical Imaging Computing, Department of Medical Physics and Biomedical Engineering, University College of London; Universitat Oberta de Catalunya, Barcelona, Spain; National Institute for Health Research (NIHR) University College London Hospitals (UCLH) Biomedical Research Centre; Department of Radiology and Nuclear Medicine, Amsterdam University Medical Centre, the Netherlands	Analysis or interpretation of data
Olga Ciccarelli, MD, PhD, FRCP	Queen Square MS Centre, Department of Neuroinflammation, UCL Queen Square Institute of Neurology, Faculty of Brain Science, University College of London; National Institute for Health Research (NIHR) University College London Hospitals (UCLH) Biomedical Research Centre	Drafting/revision of the manuscript for content, including medical writing for content; study concept or design; and analysis or interpretation of data

References

- Thompson AJ, Banwell BL, Barkhof F, et al. Diagnosis of multiple sclerosis: 2017 revisions of the McDonald criteria. *Lancet Neurol.* 2018;17(2):162-173. doi:10.1016/S1474-4422(17)30470-2
- Waters P, Woodhall M, O'Connor KC, et al. MOG cell-based assay detects non-MS patients with inflammatory neurologic disease. *Neurol Neuroimmunol Neuroinflamm* 2015;2(3):89. doi:10.1212/NXI.0000000000000089
- Waters PJ, Komorowski L, Woodhall M, et al. A multicenter comparison of MOG-IgG cell-based assays. *Neurology.* 2019;92(11):e1250-e1255. doi:10.1212/WNL.00000000000007096
- Waters PJ, McKeon A, Leite MI, et al. Serologic diagnosis of NMO: a multicenter comparison of aquaporin-4-IgG assays. *Neurology.* 2012;78(9):665-671; discussion 669. doi:10.1212/WNL.0b013e318248dec1
- Marchionatti A, Woodhall M, Waters PJ, Sato DK. Detection of MOG-IgG by cell-based assay: moving from discovery to clinical practice. *Neurol Sci.* 2021;42(1):73-80. doi:10.1007/s10072-020-04828-1
- Sechi E, Buciu M, Pittock SJ, et al. Positive predictive value of myelin oligodendrocyte glycoprotein autoantibody testing. *JAMA Neurol.* 2021;78(6):741-746. doi:10.1001/jamaneurol.2021.0912
- Waters P, Fadda G, Woodhall M, et al; Canadian Pediatric Demyelinating Disease Network. Serial anti-myelin oligodendrocyte glycoprotein antibody analyses and

outcomes in children with demyelinating syndromes. *JAMA Neurol.* 2020;77(1):82-93. doi:10.1001/jamaneurol.2019.2940

- Pisani F, Sparaneo A, Tortorella C, et al. Aquaporin-4 autoantibodies in neuromyelitis optica: AQP4 isoform-dependent sensitivity and specificity. *PLoS One.* 2013;8(11):e79185. doi:10.1371/journal.pone.0079185
- Matsuoka T, Matsushita T, Kawano Y, et al. Heterogeneity of aquaporin-4 autoimmunity and spinal cord lesions in multiple sclerosis in Japanese. *Brain.* 2007;130(Pt 5):1206-1223. doi:10.1093/brain/awm027
- Matthews L, Marasco R, Jenkinson M, et al. Distinction of seropositive NMO spectrum disorder and MS brain lesion distribution. *Neurology.* 2013;80(14):1330-1337. doi:10.1212/WNL.0b013e3182887957
- Duan Y, Zhuo Z, Li H, et al. Brain structural alterations in MOG antibody diseases: a comparative study with AQP4 seropositive NMOSD and MS. *J Neurol Neurosurg Psychiatry* 2021;92(7):709-716. doi:10.1136/jnnp-2020-324826
- Filippi M, Preziosa P, Banwell BL, et al. Assessment of lesions on magnetic resonance imaging in multiple sclerosis: practical guidelines. *Brain.* 2019;142(7):1858-1875. doi:10.1093/brain/awz144
- Kim HJ, Paul F, Lana-Peixoto MA, et al; Guthy-Jackson Charitable Foundation NMO International Clinical Consortium & Biorepository. MRI characteristics of neuromyelitis optica spectrum disorder: an international update. *Neurology.* 2015;84(11):1165-1173. doi:10.1212/WNL.0000000000001367
- Cobo-Calvo A, Ruiz A, Maillart E, et al; OFSEP and NOMADMUS Study Group. Clinical spectrum and prognostic value of CNS MOG autoimmunity in adults: the MOGADOR study. *Neurology.* 2018;90(21):e1858-e1869. doi:10.1212/WNL.0000000000005560
- Ciccarelli O, Cohen JA, Reingold SC, Weinschenker BG; International Conference on Spinal Cord Involvement and Imaging in Multiple Sclerosis and Neuromyelitis Optica Spectrum Disorders. Spinal cord involvement in multiple sclerosis and neuromyelitis optica spectrum disorders. *Lancet Neurol.* 2019;18(2):185-197. doi:10.1016/S1474-4422(18)30460-5
- Sechi E, Krecke KN, Messina SA, et al. Comparison of MRI lesion evolution in different central nervous system demyelinating disorders. *Neurology.* 2021;97(11):e1097-e1109. doi:10.1212/WNL.0000000000012467
- Geraldes R, Ciccarelli O, Barkhof F, et al; MAGNIMS study group. The current role of MRI in differentiating multiple sclerosis from its imaging mimics. *Nat Rev Neurol.* 2018;14(4):199-213. doi:10.1038/nrneurol.2018.14
- Thompson AJ, Banwell BL, Barkhof F, et al. Diagnosis of multiple sclerosis: 2017 revisions of the McDonald criteria. *Lancet Neurol.* 2018;17(2):162-173. doi:10.1016/S1474-4422(17)30470-2
- Calabrese M, Oh MS, Favaretto A, et al. No MRI evidence of cortical lesions in neuromyelitis optica. *Neurology.* 2012;79(16):1671-1676. doi:10.1212/WNL.0b013e31826e9a96
- Messina S, Mariano R, Roca-Fernandez A, et al. Contrasting the brain imaging features of MOG-antibody disease, with AQP4-antibody NMOSD and multiple sclerosis. 2021. doi:10.1177/13524585211018987
- Cortese R, Magnollay L, Tur C, et al. Value of the central vein sign at 3T to differentiate MS from seropositive NMOSD. *Neurology.* 2018;90(14):1183-1190. doi:10.1212/WNL.0000000000005256
- Ciotti JR, Eby NS, Brier MR, et al. Central vein sign and other radiographic features distinguishing myelin oligodendrocyte glycoprotein antibody disease from multiple sclerosis and aquaporin-4 antibody-positive neuromyelitis optica. *Mult Scler.* 2022;28(1):49-60. doi:10.1177/13524585211007086
- Matthews L, Kolind S, Brazier A, et al. Imaging surrogates of disease activity in neuromyelitis optica allow distinction from multiple sclerosis. *PLoS One.* 2015;10(9):e0137715. doi:10.1371/journal.pone.0137715
- Chien C, Scheel M, Schmitz-Hübsch T, et al. Spinal cord lesions and atrophy in NMOSD with AQP4-IgG and MOG-IgG associated autoimmunity. *Mult Scler.* 2019;25(14):1926-1936. doi:10.1177/1352458518815596
- Mariano R, Messina S, Roca-Fernandez A, Leite MI, Kong Y, Palace JA. Quantitative spinal cord MRI in MOG-antibody disease, neuromyelitis optica and multiple sclerosis. *Brain.* 2021;144(1):198-212. doi:10.1093/brain/awaa347
- Flanagan EP. Neuromyelitis optica spectrum disorder and other non-multiple sclerosis central nervous system inflammatory diseases. *Continuum.* 2019;25(3):815-844. doi:10.1212/CON.0000000000000742
- Silbermann E, Wooliscroft L, Bourdette D. Using the anterior visual system to assess neuroprotection and remyelination in multiple sclerosis trials. *Curr Neurol Neurosci Rep.* 2018;18(8):49-9. doi:10.1007/s11910-018-0858-y
- Trip SA, Schlottmann PG, Jones SJ, et al. Optic nerve magnetization transfer imaging and measures of axonal loss and demyelination in optic neuritis. *Mult Scler.* 2007;13(7):875-879. doi:10.1177/1352458507076952
- Klistorner A, Chaganti J, Garrick R, Moffat K, Yiannikas C. Magnetisation transfer ratio in optic neuritis is associated with axonal loss, but not with demyelination. *Neuroimage.* 2011;56(1):21-26. doi:10.1016/j.neuroimage.2011.02.041
- Filippatou AG, Mukharesh L, Saidha S, Calabresi PA, Sotirchos ES. AQP4-IgG and MOG-IgG related optic neuritis—prevalence, optical coherence tomography findings, and visual outcomes: a systematic review and meta-analysis. *Front Neurol.* 2020;11:540156. doi:10.3389/fneur.2020.540156
- Outteryck O, Majed BILAL, Defoort-Dhellemmes S, Vermersch P, Zéphir H. A comparative optical coherence tomography study in neuromyelitis optica spectrum disorder and multiple sclerosis. *Mult Scler.* 2015;21(14):1781-1793. doi:10.1177/1352458515578888
- Stiebel-Kalish H, Lotan I, Brody J, et al. Retinal nerve fiber layer may be better preserved in MOG-IgG versus AQP4-IgG optic neuritis: a cohort study. *PLoS One.* 2017 12(1):e0170847. doi:10.1371/journal.pone.0170847

33. Wingerchuk DM, Banwell B, Bennett JL, et al; International Panel for NMO Diagnosis. International consensus diagnostic criteria for neuromyelitis optica spectrum disorders. *Neurology*. 2015;85(2):177-189. doi:10.1212/WNL.0000000000001729
34. Marignier R, Hacoen Y, Cobo-Calvo A, et al. Myelin-oligodendrocyte glycoprotein antibody-associated disease. *Lancet Neurol*. 2021;20(9):762-772. doi:10.1016/S1474-4422(21)00218-0
35. Fischer JS, Rudick RA, Cutter GR, Reingold SC. The Multiple Sclerosis Functional Composite Measure (MSFC): an integrated approach to MS clinical outcome assessment. National MS Society Clinical Outcomes Assessment Task Force. *Mult Scler*. 1999;5(4):244-250. doi:10.1177/135245859900500409
36. Tewarie P, Balk L, Costello F, et al. The OSCAR-IB consensus criteria for retinal OCT quality assessment. *PLoS One*. 2012;7(4):e34823. doi:10.1371/journal.pone.0034823
37. Cardoso MJ, Modat M, Wolz R, et al. Geodesic information flows: spatially-variant graphs and their application to segmentation and fusion. *IEEE Trans Med Imaging*. 2015;34(9):1976-1988. doi:10.1109/TMI.2015.2418298
38. Prados F, Cardoso MJ, Kanber B, et al. A multi-time-point modality-agnostic patch-based method for lesion filling in multiple sclerosis. *Neuroimage*. 2016;139:376-384. doi:10.1016/j.neuroimage.2016.06.053
39. Sethi V, Youstry TA, Muhlert N, et al. Improved detection of cortical MS lesions with phase-sensitive inversion recovery MRI. *J Neurol Neurosurg Psychiatry*. 2012;83(9):877-882. doi:10.1136/jnnp-2012-303023
40. Sati P, Oh J, Todd Constable R, et al. The central vein sign and its clinical evaluation for the diagnosis of multiple sclerosis: a consensus statement from the North American Imaging in Multiple Sclerosis Cooperative. *Nat Rev Neurol*. 2016;12(12):714-722. doi:10.1038/nrneuro.2016.166
41. Horsfield MA, Sala S, Neema M, et al. Rapid semi-automatic segmentation of the spinal cord from magnetic resonance images: application in multiple sclerosis. *Neuroimage*. 2010;50(2):446-455. doi:10.1016/j.neuroimage.2009.12.121
42. Jenkinson M, Beckmann CF, Behrens TEJ, Woolrich MW, Smith SM. FSL. *Neuroimage*. 2012;62(2):782-790. doi:10.1016/j.neuroimage.2011.09.015
43. De Leener B, Lévy S, Dupont SM, et al. SCT: spinal Cord Toolbox, an open-source software for processing spinal cord MRI data. *Neuroimage*. 2017;145(Pt A):24-43. doi:10.1016/j.neuroimage.2016.10.009
44. Höftberger R, Guo Y, Flanagan EP, et al. The pathology of central nervous system inflammatory demyelinating disease accompanying myelin oligodendrocyte glycoprotein autoantibody. *Acta Neuropathol*. 2020;139(5):875-892. doi:10.1007/s00401-020-02132-y
45. Sharma R, Fischer MT, Bauer J, et al. Inflammation induced by innate immunity in the central nervous system leads to primary astrocyte dysfunction followed by demyelination. *Acta Neuropathol*. 2010;120(2):223-236. doi:10.1007/s00401-010-0704-z
46. Uzawa A, Mori M, Kuwabara S. Different patterns of brainstem and cerebellar MRI abnormalities in demyelinating disorders with MOG and aquaporin-4 antibodies. *J Neurol Neurosurg Psychiatry*. 2021;92(4):348. doi:10.1136/jnnp-2020-325503
47. Bouman PM, Steenwijk MD, Pouwels PJW, et al. Histopathology-validated recommendations for cortical lesion imaging in multiple sclerosis. *Brain*. 2020;143(10):2988-2997. doi:10.1093/brain/awaa233
48. Narayan RN, McCreary M, Conger D, Wang C, Greenberg BM. Unique characteristics of optical coherence tomography (OCT) results and visual acuity testing in myelin oligodendrocyte glycoprotein (MOG) antibody positive pediatric patients. *Mult Scler Relat Disord*. 2019;28:86-90. doi:10.1016/j.msard.2018.11.026
49. Eshaghi A, Wottschel V, Cortese R, et al. Gray matter MRI differentiates neuromyelitis optica from multiple sclerosis using random forest. *Neurology*. 2016;87(23):2463-2470. doi:10.1212/WNL.0000000000003395
50. Sastre-Garriga J, Pareto D, Battaglini M, et al; MAGNIMS study group. MAGNIMS consensus recommendations on the use of brain and spinal cord atrophy measures in clinical practice. *Nat Rev Neurol*. 2020;16(3):171-182. doi:10.1038/s41582-020-0314-x

Neurology[®]

Differentiating Multiple Sclerosis From AQP4-Neuromyelitis Optica Spectrum Disorder and MOG-Antibody Disease With Imaging

Rosa Cortese, Ferran Prados Carrasco, Carmen Tur, et al.

Neurology 2023;100:e308-e323 Published Online before print October 3, 2022

DOI 10.1212/WNL.0000000000201465

This information is current as of October 3, 2022

Updated Information & Services	including high resolution figures, can be found at: http://n.neurology.org/content/100/3/e308.full
References	This article cites 50 articles, 12 of which you can access for free at: http://n.neurology.org/content/100/3/e308.full#ref-list-1
Subspecialty Collections	This article, along with others on similar topics, appears in the following collection(s): All Demyelinating disease (CNS) http://n.neurology.org/cgi/collection/all_demyelinating_disease_cns Class II http://n.neurology.org/cgi/collection/class_ii Devic's syndrome http://n.neurology.org/cgi/collection/devics_syndrome MRI http://n.neurology.org/cgi/collection/mri Multiple sclerosis http://n.neurology.org/cgi/collection/multiple_sclerosis
Permissions & Licensing	Information about reproducing this article in parts (figures, tables) or in its entirety can be found online at: http://www.neurology.org/about/about_the_journal#permissions
Reprints	Information about ordering reprints can be found online: http://n.neurology.org/subscribers/advertise

Neurology® is the official journal of the American Academy of Neurology. Published continuously since 1951, it is now a weekly with 48 issues per year. Copyright © 2022 The Author(s). Published by Wolters Kluwer Health, Inc. on behalf of the American Academy of Neurology. All rights reserved. Print ISSN: 0028-3878. Online ISSN: 1526-632X.

