

# Clinical Reasoning: A Teenage Girl With Progressive Hyperkinetic Movements, Seizures, and Encephalopathy

Sonia Khamis, MRCPCH, Maria R. Mitakidou, MRCPCH, Michael Champion, MBBS, Sushma Goyal, MBBS, Rachel L. Jones, MBBS, Ata Siddiqui, MBBS, Saraswathy Sabanathan, PhD, Tammy Hedderly, MD, Jean-Pierre Lin, PhD, Heinz Jungbluth, MD, PhD, and Apostolos Papandreou, PhD

## Correspondence

Dr. Papandreou  
apostolos.papandreou@  
ucl.ac.uk

*Neurology*® 2023;100:30-37. doi:10.1212/WNL.0000000000201385

## Abstract

The “epilepsy-dyskinesia” spectrum is increasingly recognized in neurogenetic and neuro-metabolic conditions. It can be challenging to diagnose because of clinical and genetic heterogeneity, atypical or nonspecific presentations, and the rarity of each diagnostic entity. This is further complicated by the lack of sensitive or specific biomarkers for most nonenzymatic neurometabolic conditions. Nevertheless, clinical awareness and timely diagnosis are paramount to facilitate appropriate prognostication, counseling, and management. This report describes a case of a teenage girl who had presented at 14 months with a protracted illness manifesting as gastrointestinal upset and associated motor and cognitive regression. A choreoathetoid movement disorder, truncal ataxia, and microcephaly evolved after the acute phase. Neurometabolic and inflammatory investigations, EEG, brain MRI, muscle biopsy (including respiratory chain enzyme studies), and targeted genetic testing were unremarkable. A second distinct regression phase ensued at 14 years consisting of encephalopathy, multifocal motor seizures, absent deep tendon reflexes and worsening movements, gut dysmotility, and dysphagia. Video EEGs showed an evolving developmental and epileptic encephalopathy with multifocal seizures and nonepileptic movements. MRI of the brain revealed evolving and fluctuating patchy bihemispheric cortical changes, cerebellar atrophy with signal change, mild generalized brain volume loss, and abnormal lactate on MR spectroscopy. The article discusses the differential diagnostic approach and management options for patients presenting with neurologic regression, encephalopathy, seizures, and hyperkinetic movements. It also emphasizes the utility of next-generation sequencing in providing a rapid, efficient, cost-effective way of determining the underlying etiology of complex neurologic presentations.

---

From the Paediatric Neurology Department, Evelina London Children's Hospital, Guy's & St Thomas' NHS Foundation Trust, London, UK; Metabolic Medicine Department, Evelina London Children's Hospital, London, UK; Clinical Neurophysiology Department, Evelina London Children's Hospital, London, UK; Clinical Genetics Department, Guys and St Thomas Hospital, London, UK; Neuroradiology Department, Evelina London Children's Hospital, London, UK; Women and Children's Health Institute, Faculty of Life Sciences & Medicine, King's College London, UK; Randall Centre for Cell and Molecular Biophysics, Muscle Signalling Section, Faculty of Life Sciences and Medicine (FoLSM), King's College London, UK; and Molecular Neurosciences, Developmental Neurosciences Programme, UCL Great Ormond Street Institute of Child Health, London, UK.

Go to [Neurology.org/N](https://www.neurology.org/N) for full disclosures. Funding information and disclosures deemed relevant by the authors, if any, are provided at the end of the article.

# Glossary

WES = whole-exome sequencing.

## Section 1

A female with normal early neurodevelopment and non-consanguineous White parents presented at 14 months of life, 1 month after her MMR vaccine, with pyrexia, vomiting, and protracted encephalopathy. After slow recovery over weeks, motor and language regression, ataxia, 4-limb choreoathetosis, and hand-wringing stereotypies became evident. Extensive CSF, blood, and urine neurometabolic, inflammatory, and immunologic investigations (including CSF cell counts, protein, lactate, oligoclonal bands, and autoantibodies), muscle biopsy (histopathology and respiratory chain enzyme analysis), and brain MRI were unremarkable. CGH array analysis and targeted genetic testing (e.g., *MECP2* sequencing) were normal. Whole-exome sequencing (WES) failed because of poor DNA sample quality. The patient made slow subsequent developmental progress. Progressive microcephaly (from normal to 6th percentile) was detected on follow-up.

At 14 years, the patient could crawl, pull herself to supported standing, self-propel in a wheelchair, self-feed, and use nonverbal cues to communicate. She was short-sighted, and hearing was

normal. However, 4 weeks after her human papillomavirus vaccination, she developed acute-onset vomiting, progressive lethargy, and profound encephalopathy. Prominent hyperkinetic movements were noted, including four-limb choreoathetosis, multifocal myoclonus, four-limb and trunk dystonic posturing, orofacial/lingual dyskinesias, significant bulbar dysfunction, and dysphagia. Limb tone was variable, with central hypotonia and areflexia. Serial video EEGs (Figure 1) showed multifocal, right predominant epileptiform activity, partially responsive to antiepileptics. Repeat MRI (Figure 2) revealed patchy bihemispheric cortical T2 hyperintensities with diffusion-weighted restriction, progressive cerebellar atrophy, and mild generalized brain volume loss. MR spectroscopy showed an abnormal lactate peak.

After a progressive two-month deterioration characterized by persistent encephalopathy, disabling hyperkinesias, and worsening dysphagia, she passed away because of upper airway secretion pooling and respiratory arrest.

### Question for Consideration:

1. What is the differential diagnosis?

Figure 1 Video EEG



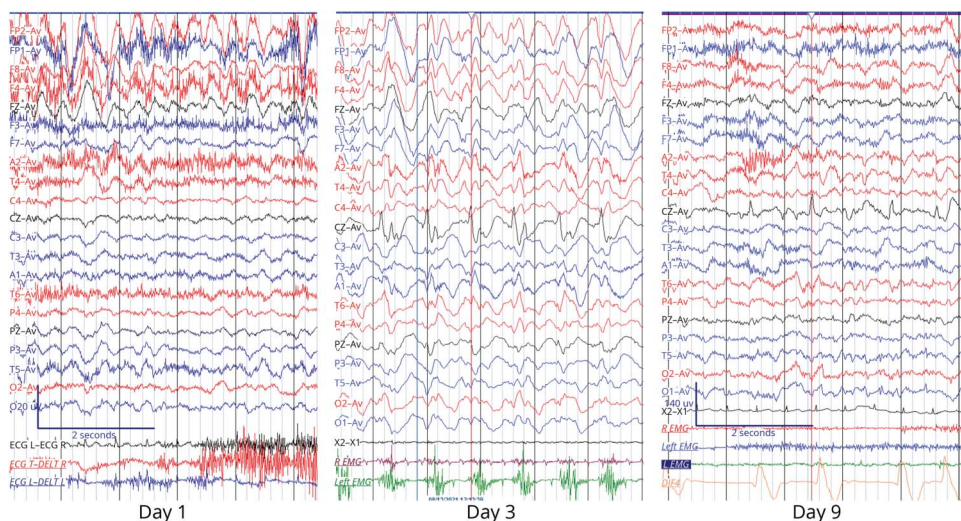

Day 1: The first EEG performed to exclude nonconvulsive status was contaminated with excess movement and muscle EMG artefact. Underlying this, the EEG showed diffuse background attenuation with nonrecruiting bifrontal 2-3-Hz slow waves (and some spikes intermixed over the right frontocentral-temporal); this was partially responsive to antiepileptics. The last 2 channels are EMG polygraphy from the right and left deltoid. Day 3: Over the course of the next week, focal motor seizures were recorded, with some showing retained awareness; these were very difficult to delineate from the more pronounced and intrusive movement disorder. The seizures recorded consisted of clonic jerking of either lower limb, at times becoming bilateral. A midline focal ictal EEG correlate was seen [consistent sharp wave over Cz (vertex) preceding each clonus] and concordant with the semiology. Background shows diffuse rhythmic slowing with spikes and slow waves. The last channel in green is EMG polygraphy from the left quadriceps showing left leg clonus. Day 9: In the last recording over a 50-minute period, 14 self-terminating intermittent focal clonic seizures were recorded, involving the right lower limb. Many other movements did not have an ictal EEG correlate. The last channel in orange is EMG polygraphy showing clonus of the right foot. Preceding Cz sharp wave is seen. Overall, the EEG evolution was in keeping with a genetic developmental and epileptic encephalopathy with a movement disorder.

**Figure 2** MR Imaging



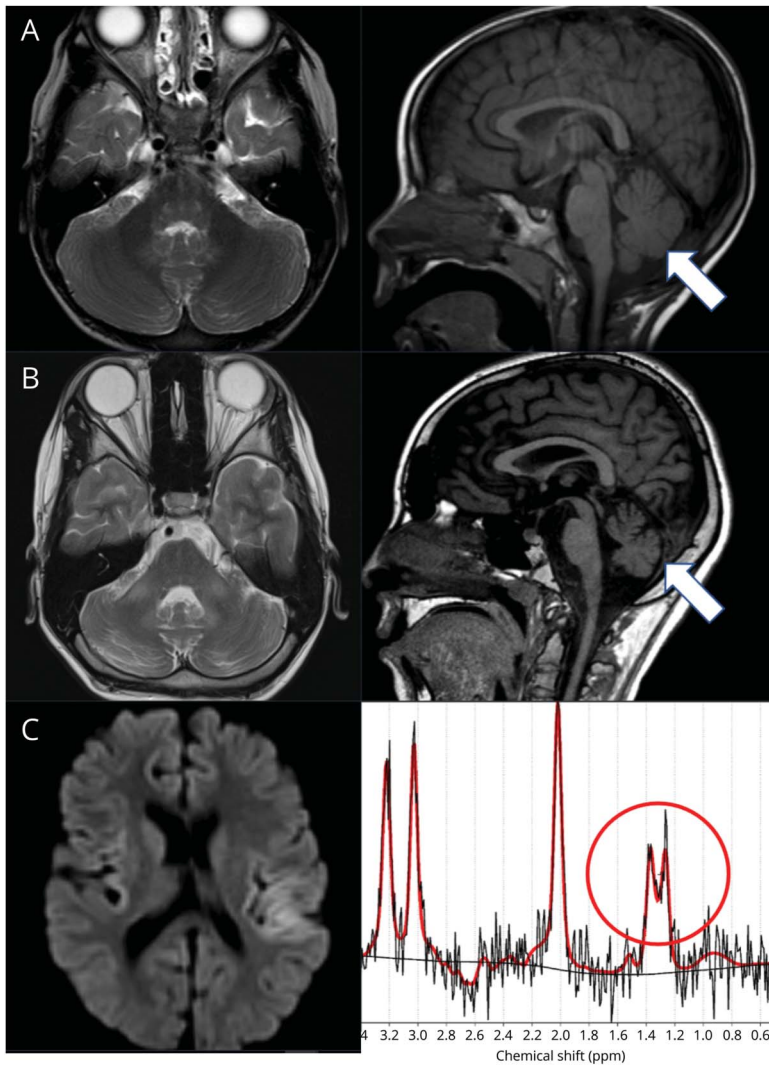

(A) Axial T2-weighted and sagittal T1-weighted images from a scan obtained at age 3 years. (B) Corresponding images obtained at age 14 years showing progressive cerebellar atrophy (arrows), abnormal signal in the deep cerebellar white matter and in the middle cerebellar peduncles. (C) Diffusion-weighted imaging showing bilateral patchy areas of cortical diffusion restriction and a MR spectroscopy from the cerebellum showing an abnormal elevated lactate doublet peak (red circle).

GO TO SECTION 2

## Section 2

Our case's progressive, stepwise deterioration pointed to a neurodegenerative, mitochondrial, or neurometabolic disorder. Despite normal plasma/CSF lactate values and unremarkable muscle histopathology and respiratory chain analysis, mitochondrial cytopathies were considered. *POLG*-related disease and other mitochondrial DNA (mtDNA) depletion syndromes (MDDS)<sup>1</sup> may have similar clinical manifestations, including continuous focal motor seizures on a background of evolving encephalopathy. Other mitochondrial cytopathies including mitochondrial encephalomyopathy, lactic acidosis, and stroke-like episodes or MELAS—mostly because of the mitochondrial DNA (mtDNA) m.3243A>G *MT-TL1* pathogenic variant—were included in the differential because of MRI T2 hyperintensity, diffusion restriction, and abnormal MRS lactate peak.<sup>2</sup> However, there was no lactic acidemia on repeated measurements and no ragged-red fibers on muscle biopsy.

Other neurogenetic and neurodegenerative conditions can have similar manifestations. Loss of skills, postnatal microcephaly,

and emergence of hand-wringing stereotypies or other abnormal movements occur in *MECP2*-related and similar ('Rett-like')<sup>3</sup> disorders. Infantile neuroaxonal dystrophy caused by recessive *PLA2G6* mutations also presents with early-onset neurodegeneration, hyperkinetic movement disorders, axonal-type sensorimotor neuropathy, and later-onset epilepsy and bulbar dysfunction.<sup>4</sup> However, no other *PLA2G6*-related radiologic findings (e.g., pallidal iron deposition, claval hypertrophy, or thin vertically oriented corpus callosum) were present on serial neuroimaging.

Finally, the biphasic deterioration and fluctuating patchy cortical MRI changes could be consistent with inflammatory or postinfective processes. However, in both presentations, CSF was acellular with normal glucose/protein and negative oligoclonal bands. Blood/CSF inflammatory markers, cultures, and autoantibodies were also negative.

### Question for Consideration:

1. Can you think of other investigations to help establish the diagnosis?

GO TO SECTION 3

## Section 3

The lack of ultra-sensitive or specific biomarkers for most non-enzymatic neurometabolic and mitochondrial conditions further complicates the differential diagnostic process in similar cases. Reliable biomarkers are crucial for facilitating rapid diagnosis and monitoring disease severity and response to therapeutic interventions. The latter is increasingly pertinent because an ever growing number of disease-specific, effective, novel therapeutics become available.<sup>5</sup> Serum FGF-21, a cytokine which regulates lipid metabolism and the starvation response, can be useful when suspecting mitochondrial cytopathies; however, patient values can overlap with controls and similarly presenting non-mitochondrial conditions.<sup>6</sup> POLG-related disease is linked to distinct CSF neurotransmitter signatures (such as high homovanillic acid, 5-hydroxyindoleacetic acid, and neopterin), but this is neither very sensitive nor specific.<sup>7</sup> In addition, such investigations are expensive, difficult to organize, or unavailable in many clinical settings.

Overall, the most cost-effective, highest diagnostic yield investigation in similar situations is WES/whole-genome sequencing (WGS), including immediate family members.<sup>8</sup> In our case, WES failed after first presentation and was not immediately repeated because of eventual clinical stabilization and slow

regaining of developmental skills; thus, targeted gene testing to exclude pertinent entities (e.g., *MECP2* and *PLA2G6*) was performed instead. However, during the second period of regression, rapid trio WES was requested. WGS can identify many small mtDNA deletions or mutations.<sup>9</sup> However, rapid trio WES (in parallel with mtDNA sequencing from stored muscle) was prioritized because of the fast clinical deterioration and the test's two-week turnaround time. Eventually, compound heterozygous pathogenic *TWINK* variants were identified including novel maternally inherited c.1267A; p.(Thr423Ser) and previously reported, paternally inherited c.1523A; p.(Tyr508Cys).<sup>10</sup>

It is of importance that mtDNA genome sequencing was not performed after the initial neuroregression but requested after the second. The test used stored muscle tissue, but analysis was eventually impossible because of an insufficient sample. Apart from mtDNA copy number reduction, defects in mtDNA replication also led to mtDNA mutations/deletions that could contribute to the clinical phenotype. When suspecting MDDS, mtDNA sequencing should be considered early on and/or in parallel with WES/WGS.

### Question for Consideration:

1. What do you think about the reported temporal relation to vaccinations?

GO TO SECTION 4

## Section 4

The temporal association between clinical deterioration and vaccinations is likely coincidental or the result of over reporting. Our patient was up to date with immunizations and had previously received several other vaccinations that did not provoke neuroregression. Adherence to childhood vaccinations should be advocated for all children, especially for mitochondrial disorders where infections are well-recognized triggers for neurodegeneration.<sup>11</sup> The pathophysiologic mechanisms behind this are not well understood; however, the energy-deplete state could prime the brain for injury triggered and propagated by energy-demanding processes (e.g., infections).<sup>7</sup> Adverse effects of the host-defense mechanisms on the already impaired mitochondrial function have also been hypothesized.<sup>11</sup>

## Discussion

Cells contain thousands of mtDNA copies. MtDNA is maintained by several nuclear-encoded genes, mutations which lead to mtDNA depletion or defective maintenance. MtDNA quantity and quality reduction leads to (1) defective mitochondrial respiratory chain complex subunit production and reduced energy within cells and (2) subsequent affected tissue and organ dysfunction that manifests in a heterogeneous spectrum referred to as MDDS.<sup>1</sup>

*TWINK* (also known as *C10orf2*) is a nuclear gene crucial for mtDNA replication and maintenance.<sup>1,10</sup> The encoded protein ('Twinkle'), the main mtDNA replicase in the mtDNA replisome, unwinds the mtDNA helix for replication by polymerase gamma (POLG). *TWINK* mutations cause a MDDS,<sup>1</sup> with variable clinicoradiologic manifestations.<sup>1,10,12</sup>

Our patient manifested with a clinicoradiologic constellation consistent with Infantile-Onset Spinocerebellar Ataxia (IOSCA).<sup>1,10,12</sup> *TWINK*-related MDDS presentations range from Progressive External Ophthalmoplegia in dominant inheritance to Alpers syndrome, *POLG*-like disorders, Perrault syndrome (e.g., sensorineural hearing loss, ataxia, and ovarian dysfunction), and IOSCA, in cases of recessive/biallelic pathogenic variants.<sup>1,10,12</sup> The IOSCA spectrum encompasses progressive early encephalopathy with epilepsy, myopathy, sensory axonal neuropathy with areflexia, movement disorders (ataxia, orofacial dyskinesias, and myoclonus), hearing loss, ophthalmoplegia, liver dysfunction, proximal renal tubulopathy, and hypergonadotropic hypogonadism.<sup>12</sup> Several of these features were present in our case including progressive cerebellar atrophy and areflexia, suggestive of underlying neuropathy. Other IOSCA-related features were absent because our patient exhibited pubertal signs (recent growth spurt and breast development), normal liver/kidney function, and no reported hearing difficulties, which emphasizes the clinical heterogeneity encountered in *TWINK*-related disorders and MDDS in general.<sup>1</sup> The mechanisms underpinning this heterogeneity are

poorly understood; however, mutation types can influence clinical presentations, and the novel pathogenic variant identified in our patient might contribute toward the observed phenotype.

Comanifestation of epileptic seizures and nonepileptic abnormal movements is increasingly recognized in neurogenetic and neurometabolic conditions<sup>13</sup> and important to consider for prompt recognition and treatment. As in our case, movement disorders can be prominent and disabling in mitochondrial cytopathies; they are primarily hyperkinetic in childhood, with more prevalent hypokinetic/Parkinsonian features in adulthood.<sup>7,13,14</sup> The "epilepsy-dyskinesia" spectrum can be diagnostically challenging because of clinical and genetic heterogeneity, frequently atypical or nonspecific presentations, lack of biomarkers, and rarity of each condition. Hence, a high index of suspicion and/or prompt referral to expert centers is warranted.

In our case, rapid trio WES facilitated early diagnosis, appropriate counseling, and further multidisciplinary management toward palliation. Rapid sequencing modalities are becoming increasingly available in the clinical setting<sup>8</sup> and associated with cost-effectiveness and high diagnostic yield. These tests should be considered early on when suspecting monogenic neurometabolic/neurodegenerative conditions.

Finally, management of mitochondrial cytopathies involves a multidisciplinary team approach with the aim to alleviate disability, prevent secondary complications, and improve life quality. For our patient, especially after the latter regression, "mitochondrial cocktails" were considered but not administered. Vitamin supplementation and antioxidant administration are often advocated and may have a role,<sup>15</sup> but efficacy-related data are scarce, and more studies are warranted to further establish their utility.

In conclusion, MDDS is clinically and genetically heterogeneous but should be considered in children with progressive or stepwise neurologic deterioration. Next-generation sequencing represents a rapid, cost-effective, relatively high-yield investigation in these cases. To improve the diagnostic process, a high index of suspicion and early referral to expert centers is key, but more research is also needed for identification of disease-specific, sensitive biomarkers.

## Study Funding

This study was supported by the National Institute for Health Research Biomedical Research Centre at Great Ormond Street Hospital for Children NHS Foundation Trust and University College London.

## Disclosure

Dr. Papandreou is funded by an NIHR Great Ormond Street Hospital Biomedical Research Centre Catalyst Fellowship. The other authors report no relevant disclosures. Go to [Neurology.org/N](https://www.neurology.org/N) for full disclosures.

## Publication History

Received by *Neurology* March 1, 2022. Accepted in final form August 26, 2022. Submitted and externally peer reviewed. The handling editor was Whitley Aamodt, MD, MPH.

## Appendix Authors

Name	Location	Contributions
<b>Sonia Khamis, MRCPCH</b>	Paediatric Neurology department, Evelina London Children's Hospital, Guy's & St Thomas' NHS Foundation Trust, London, United Kingdom	Drafting/revision of the manuscript for content, including medical writing for content; Major role in the acquisition of data; Analysis or interpretation of data
<b>Maria R. Mitakidou, MRCPCH</b>	Paediatric Neurology department, Evelina London Children's Hospital, Guy's & St Thomas' NHS Foundation Trust, London, United Kingdom	Drafting/revision of the manuscript for content, including medical writing for content; Major role in the acquisition of data
<b>Michael Champion, MBBS</b>	Metabolic Medicine department, Evelina London Children's Hospital, London, United Kingdom	Drafting/revision of the manuscript for content, including medical writing for content; Analysis or interpretation of data
<b>Sushma Goyal, MBBS</b>	Clinical Neurophysiology department, Evelina London Children's Hospital, London, United Kingdom	Major role in the acquisition of data; Analysis or interpretation of data
<b>Rachel L. Jones, MBBS</b>	Clinical Genetics department, Guys and St Thomas Hospital, London, United Kingdom	Drafting/revision of the manuscript for content, including medical writing for content; Major role in the acquisition of data; Analysis or interpretation of data
<b>Ata Siddiqui, MBBS</b>	Neuroradiology department, Evelina London Children's Hospital, London, United Kingdom	Drafting/revision of the manuscript for content, including medical writing for content; Major role in the acquisition of data; Analysis or interpretation of data
<b>Saraswathy Sabanathan, PhD</b>	Paediatric Neurology department, Evelina London Children's Hospital, Guy's & St Thomas' NHS Foundation Trust, London, United Kingdom	Drafting/revision of the manuscript for content, including medical writing for content; Major role in the acquisition of data
<b>Tammy Hedderly, MD</b>	Paediatric Neurology department, Evelina London Children's Hospital, Guy's & St Thomas' NHS Foundation Trust, London, United Kingdom; Women and Children's Health Institute, Faculty of Life Sciences & Medicine, King's College London, United Kingdom	Drafting/revision of the manuscript for content, including medical writing for content; Analysis or interpretation of data
<b>Jean-Pierre Lin, PhD</b>	Paediatric Neurology department, Evelina London Children's Hospital, Guy's & St Thomas' NHS Foundation Trust, London, United Kingdom; Women and Children's Health Institute, Faculty of Life Sciences & Medicine, King's College London, United Kingdom	Drafting/revision of the manuscript for content, including medical writing for content; Analysis or interpretation of data

## Appendix (continued)

Name	Location	Contributions
<b>Heinz Jungbluth, MD, PhD</b>	Paediatric Neurology department, Evelina London Children's Hospital, Guy's & St Thomas' NHS Foundation Trust, London, United Kingdom; Randall Centre for Cell and Molecular Biophysics, Muscle Signalling Section, Faculty of Life Sciences and Medicine (FoLSM), King's College London, United Kingdom	Drafting/revision of the manuscript for content, including medical writing for content; Analysis or interpretation of data
<b>Apostolos Papandreou, PhD</b>	Paediatric Neurology department, Evelina London Children's Hospital, Guy's & St Thomas' NHS Foundation Trust, London, United Kingdom; Molecular Neurosciences, Developmental Neurosciences programme, UCL Great Ormond Street Institute of Child Health, London, United Kingdom	Drafting/revision of the manuscript for content, including medical writing for content; Major role in the acquisition of data; Study concept or design; Analysis or interpretation of data

## References

1. El-Hattab AW, Scaglia F. Mitochondrial DNA depletion syndromes: review and updates of genetic basis, manifestations, and therapeutic options. *Neurotherapeutics*. 2013;10(2), 186-198.
2. El-Hattab AW, Almannai M, Scaglia F, Melas. In: Adam MP, Ardinger HH, Pagon RA, et al, eds. GeneReviews(\*). University of Washington, Seattle Copyright © 1993-2022, University of Washington, Seattle. GeneReviews is a registered trademark of the University of Washington, Seattle. All rights reserved., 1993.
3. Seltzer LE, Paciorkowski AR. Genetic disorders associated with postnatal microcephaly. *Am J Med Genet C Semin Med Genet*. 2014;166c(2), 140-155.
4. Gregory A, Kurian MA, Maher ER, Hogarth P, Hayflick SJ. PLA2G6-Associated neurodegeneration. In: Adam MP, Ardinger HH, Pagon RA, et al, eds. GeneReviews(\*). University of Washington, Seattle Copyright © 1993-2022, University of Washington, Seattle. GeneReviews is a registered trademark of the University of Washington, Seattle. All rights reserved., 1993.
5. Schulz A, Ajayi T, Specchio N, de Los Reyes E, Gissen P, Ballon D, Dyke JP, Cahan H, Slasor P, Jacoby D, Kohlschütter A; CLN2 Study Group. Study of intraventricular cerliponase alfa for CLN2 disease. *New Engl J Med*. 2018;378(20), 1898-1907.
6. Lehtonen JM, Forsström S, Bottani E, Viscomi C, Baris OR, Isoniemi H, Hockerstedt K, Osterlund P, Hurme M, Jylhava J, Leppä S, Markkula R, Helio T, Mombelli G, Uusimaa J, Laaksonen R, Laaksovirta H, Auranen M, Zeviani M, Smeitink J, Wiesner RJ, Nakada K, Isohanni P, Suomalainen A. FGF21 is a biomarker for mitochondrial translation and mtDNA maintenance disorders. *Neurology*. 2016;87(22), 2290-2299.
7. Papandreou A, Rahman S, Fratter C, Ng J, Meyer E, Carr LJ, Champion M, Clarke A, Gissen P, Hemingway C, Hussain N, Jayawant S, King MD, Lynch BJ, Mewasingh L, Patel J, Prabhakar P, Neergheen V, Pope S, Heales SJR, Poulton J, Kurian MA. Spectrum of movement disorders and neurotransmitter abnormalities in paediatric POLG disease. *J Inherit Metab Dis*. 2018;41(6), 1275-1283.
8. Australian Genomics Health Alliance Acute Care Flagship, Eggers S, Patel C, Patel C, et al. Feasibility of ultra-rapid exome sequencing in critically ill infants and children with suspected monogenic conditions in the Australian public health care system. *Jama*. 2020;323(24), 2503-2511.
9. Schon KR, Horvath R, Wei W, Calabrese C, Tucci A, Ibanez K, Ratnaike T, Pitceathly RDS, Bugiardini E, Quinlivan R, Hanna MG, Clement E, Ashton E, Sayer JA, Brennan P, Josifova D, Izatt L, Fratter C, Nesbitt V, Barrett T, McMullen DJ, Smith A, Deshpande C, Smithson SF, Festenstein R, Canham N, Caulfield M, Houlden H, Rahman S, Chinnery PF; Genomics England Research Consortium. Use of whole genome sequencing to determine genetic basis of suspected mitochondrial disorders: cohort study. *Bmj*. 2021;375:e066288.
10. Nikali K, Suomalainen A, Saharinen J, Kuokkanen M, Spelbrink JN, Lonnqvist T, Peltonen L. Infantile onset spinocerebellar ataxia is caused by recessive mutations in mitochondrial proteins Twinkle and Twinky. *Hum Mol Genet*. 2005;14(20), 2981-2990.
11. Edmonds JL, Kirse DJ, Kearns D, Deutsch R, Spruijt L, Naviaux RK. The otolaryngological manifestations of mitochondrial disease and the risk of neurodegeneration with infection. *Arch Otolaryngol Head Neck Surg*. 2002;128(4), 355-362.
12. Sukhudyay B, Gevorgyan A, Sarkissian A, Boltshauser E. Expanding phenotype of mitochondrial depletion syndrome in association with TWNK mutations. *Eur J paediatric Neurol*. 2019;23(3), 537-540.

13. Papandreou A, Danti FR, Spaull R, Leuzzi V, McTague A, Kurian MA. The expanding spectrum of movement disorders in genetic epilepsies. *Develop Med Child Neurol*. 2020;62(2), 178-191.
14. Martikainen MH, Ng YS, Gorman GS, Alston CL, Blakely EL, Schaefer AM, Chinnery PE, Burn DJ, Taylor RW, McFarland R, Turnbull DM. Clinical, genetic, and radiological features of extrapyramidal movement disorders in mitochondrial disease. *JAMA Neurol*. 2016;73(6):668, 674.
15. Parikh S, Saneto R, Falk MJ, Anselm I, Cohen BH, Haas R, Medicine Society TM. A modern approach to the treatment of mitochondrial disease. *Curr Treat Options Neurol*. 2009;11(6), 414-430.

---

## Submit Your Work to *Neurology*<sup>®</sup>

*Neurology*<sup>®</sup> journal, led by Editor-in-Chief José G. Merino, MD, MPhil, wants to review your research for publication! The flagship journal of the AAN, *Neurology* publishes outstanding peer-reviewed original research articles, editorials, and reviews to enhance patient care, education, clinical research, and professionalism. The Impact Factor of the journal is 9.901.

Learn how to prepare and submit your manuscript at: [NPub.org/Authors](https://www.npub.org/authors)

---

---

## The *Neurology*<sup>®</sup> Null Hypothesis Online Collection...

### Contributing to a transparent research reporting culture!



The *Neurology* journals have partnered with the Center for Biomedical Research Transparency (CBMRT) to promote and facilitate transparent reporting of biomedical research by ensuring that all biomedical results—including negative and inconclusive results—are accessible to researchers and clinicians in the interests of full transparency and research efficiency.

*Neurology*'s Null Hypothesis Collection is a dedicated online section for well conducted negative, inconclusive, or replication studies. View the collection at: [NPub.org/NullHypothesis](https://www.npub.org/NullHypothesis)

---

---

## Disputes & Debates: Rapid Online Correspondence

The editors encourage comments on recent articles through Disputes & Debates:

Access an article at [Neurology.org/N](https://www.npub.org/N) and click on “MAKE COMMENT” beneath the article header.

Before submitting a comment to Disputes & Debates, remember the following:

- Disputes & Debates is restricted to comments about articles published in *Neurology* within 6 months of issue date, but the editors will consider a longer time period for submission if they consider the letter a significant addition to the literature
  - Read previously posted comments; redundant comments will not be posted
  - Your submission must be 200 words or less and have a maximum of 5 references; the first reference must be the article on which you are commenting
  - You can include a maximum of 5 authors (including yourself)
-



# Neurology®

## **Clinical Reasoning: A Teenage Girl With Progressive Hyperkinetic Movements, Seizures, and Encephalopathy**

Sonia Khamis, Maria R. Mitakidou, Michael Champion, et al.

*Neurology* 2023;100;30-37 Published Online before print September 21, 2022

DOI 10.1212/WNL.0000000000201385

**This information is current as of September 21, 2022**

<b>Updated Information &amp; Services</b>	including high resolution figures, can be found at: <a href="http://n.neurology.org/content/100/1/30.full">http://n.neurology.org/content/100/1/30.full</a>
<b>References</b>	This article cites 13 articles, 2 of which you can access for free at: <a href="http://n.neurology.org/content/100/1/30.full#ref-list-1">http://n.neurology.org/content/100/1/30.full#ref-list-1</a>
<b>Subspecialty Collections</b>	This article, along with others on similar topics, appears in the following collection(s): <b>All Education</b> <a href="http://n.neurology.org/cgi/collection/all_education">http://n.neurology.org/cgi/collection/all_education</a> <b>All Pediatric</b> <a href="http://n.neurology.org/cgi/collection/all_pediatric">http://n.neurology.org/cgi/collection/all_pediatric</a> <b>Mitochondrial disorders; see Genetics/Mitochondrial disorders</b> <a href="http://n.neurology.org/cgi/collection/mitochondrial_disorders_see_genetics-mitochondrial_disorders">http://n.neurology.org/cgi/collection/mitochondrial_disorders_see_genetics-mitochondrial_disorders</a> <b>Rett Syndrome</b> <a href="http://n.neurology.org/cgi/collection/rett_syndrome">http://n.neurology.org/cgi/collection/rett_syndrome</a> <b>Spinocerebellar ataxia</b> <a href="http://n.neurology.org/cgi/collection/spinocerebellar_ataxia">http://n.neurology.org/cgi/collection/spinocerebellar_ataxia</a>
<b>Permissions &amp; Licensing</b>	Information about reproducing this article in parts (figures, tables) or in its entirety can be found online at: <a href="http://www.neurology.org/about/about_the_journal#permissions">http://www.neurology.org/about/about_the_journal#permissions</a>
<b>Reprints</b>	Information about ordering reprints can be found online: <a href="http://n.neurology.org/subscribers/advertise">http://n.neurology.org/subscribers/advertise</a>

*Neurology*® is the official journal of the American Academy of Neurology. Published continuously since 1951, it is now a weekly with 48 issues per year. Copyright © 2022 American Academy of Neurology. All rights reserved. Print ISSN: 0028-3878. Online ISSN: 1526-632X.

